VOLUME - 9, ISSUE - 12, DECEMBER - 2020 • PRINT ISSN No. 2277 - 8160 • DOI : 10.36106/gjra

Original Research Paper

Radiology

Jen 199	Original Research Paper	naaioiogy		
International	"CHARACTERIZATION OF HEPATOBILIARY MASSES: A CO OF ULTRASOUND VERSUS COMPUTED TOMOGRAPHY IN HOSPITAL"			
Dr Devara Anil Kashi Vishnuvardhan	Assistant Professor, Department Of Radiology Maha Medical Sciences, Nellimarla, Vizianagaram Distr Pradesh.			
Dr Paka Lavanya*	Assistant Professor, Department Of Radiology KG College, Visakhapatnam, Andhra Pradesh. *Correspor			
Dr Sonica Sharma	Associate Professor Department Of Radiology Gitam Sciences And Research Visakhapatnam- 530045, Andh			
PACKCEPOIND II. and a share a defined an addition of the second				

ABSTRACT BACKGROUND: Hepatic and biliary lesions are defined as solid or liquid-containing masses foreign to the normal anatomy of the liver that may be told apart from the latter organ using imaging techniques. SUBJECT AND METHODS: Total of 86 patients with hepatic and biliary lesions detected with ultrasonography and computed tomography. RESULTS: Common site was liver seen in 73.3% cases followed by gall bladder in 18.6% cases and 8.1% cases were in common bile duct. CONCLUSION: USG plays an important role as an initial screening modality and as an adjunct to CECT and Triphasic CT in the evaluation of hepatic and biliary lesions.

KEYWORDS : Ultrasound, Computed Tomography And Hepatobiliary Masses.

INTRODUCTION

FOR RE

Hepatic and biliary lesions are defined as solid or liquidcontaining masses foreign to the normal anatomy of the liver that may be told apart from the latter organ using imaging techniques.[1] They may be benign, malignant or metastatic in origin. Liver masses are progressively being distinguished due to the broad utilization of the imaging modalities. Liver is inclined to threatening infections due to its signicant capacity of assimilation, detoxication and rich blood supply by hepatic artery and portal vein.[2] They can have various etiologies including congenital, neoplastic, infectious, inflammatory and trauma.[3] Commonly experienced considerable injuries incorporate pyogenic liver abscess, focal nodular hyperplasia, simple cyst, hydatid cyst and hemangiomas. Malignant lesions include hepatocellular carcinoma, intrahepatic cholangiocarcinoma. Metastatic lesions include secondaries from colon, lung, breast, stomach, pancreas, prostate, etc. Biliary tract pathologies causes acute or chronic right upper quadrant pain, jaundice or dyspepsia. Biliary tract pathologies may be benign, malignant or metastatic. Benign lesions include cholelithiasis, sludge, choledocholithiasis, choledochal cyst, gall bladder polyps, adenomyomatosis. Malignancy may occur along any part of the biliary tract from the ampulla of Vater to the smallest intrahepatic ductules and the gall bladder.[4] Carcinoma of the gall bladder (GB) is the commonest malignancy of the biliary tree.[5] Spiral CT offers numerous points of interest over ordinary dynamic CT.[6] It enables better spatial resolution in the direction of body axis and greater anatomic coverage during a single breathhold.[7] With quick presentation of multi-locator line CT scanners to the clinical climate, the utilization of a more slender segment thickness at contrast-upgraded CT for the discovery of hepatic and biliary masses has gotten an everyday practice practice.[8] Aim of the present study was to be evaluate the role of Ultrasound and Computed Tomography in hepatobiliary masses and know the exact site of origin of lesion and its extension into surrounding structures.

SUBJECT AND METHODS

This present study was conducted in the Department of Radiology, Maharajah's Institute of Medical Sciences, Nellimarla, Vizianagaram, Andhra Pradesh, Andhra Pradesh during the period from September, 2019 to August, 2020. A total of 86 patients with hepatic and biliary lesions detected with ultrasonography and computed tomography. A detailed clinical history was recorded of each patient who came to Maharajah's Institute of Medical Sciences, as per the Proforma and relevant clinical examination was done. Presence of hepatic and biliary masses on abdominal imaging (USG/CT and/or MRI) was included in the study. Traumatic liver lesions, diffuse ill defined hepatic lesions and Patients with previous hepatobiliary surgery or aspiration were excluded from the study.

Imaging Techniques

Abdominal imaging (USG/CT/MRI) was done with prior explanation of the radiological investigation and informed written consent of the patient/relatives. USG of all patients was done on Philips Affiniti 70 ultrasound machine .For ultrasound, transducers of 3.5-5 MHz frequency were used after applying jelly as a coupling agent for proper contact between the probe and the skin surface. Ultrasound evaluation were done in detail for site of origin of mass, solid or cystic nature, echotexture and echogenecity. Associated findings if any, in the abdomen were also recorded. Color/Power doppler interrogation of the lesion was done in case of solid/complex cystic lesions for the documentation of presence or absence of intralesional flow if any. A standard protocol was adopted for performing CT abdomen which was done on GE Revolution ACT 16 slice machine. Non contrast CT acquisition of abdomen was done in all cases prior to IV contrast Contrast enhanced/Triphasic CT examination was done as requested by the clinical departments. Oral contrast was given as solution of water and gastrograffin maximum of 1000-1500 ml 60 minutes prior to scanning. Intravenous nonionic iodinated contrast was administered in the dose of 1-1.5ml/kg. For triphasic CT, after oral and injection of intravenous contrast material, liver was scanned in arterial (scanning delay, 20-40 seconds), portal (scanning delay, 60-90 seconds), and equilibrium (scanning delay, 2-5 minutes) phases. Delayed phases after 5-10 minutes were acquired wherever required. Routine contrast enhanced scans comprised of single breath hold scan of entire abdomen with thin section acquisition of liver sections. The obtained data sets was sent to a 3D Workstation. The data were augmented using coronal, sagittal and oblique reconstructions. Imaging findings on ultrasound and CT were evaluated with characterization of lesion done as benign and malignant on the basis of accepted criteria listed and correlated with the clinical findings and histopathological findings.

VOLUME - 9, ISSUE - 12, DECEMBER - 2020 • PRINT ISSN No. 2277 - 8160 • DOI : 10.36106/gjra

RESULTS AND DISCUSSION

A total of 86 patients out of which 47 males and 39 females. In Fig.1, age group 0-15 years had 3 patients, 15-30 years had 9, 30-45 years had 18 patients, 45-60 years had 44 patients, 60-75 years had 10 patients, 75-90 years had 2 patients. Maximum patients (44) were seen in 45-60 years of age group and minimum patients (2) were seen in 75-90 years age group. The mean age of patients was 49.51 ± 26.21 years.

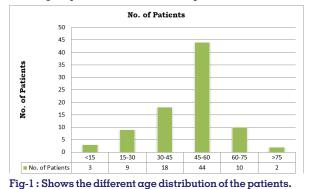

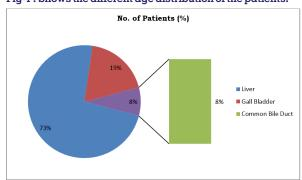

Fig.2: Shows the distribution of hepatobilairy massess.

Above fig.2, shows that common site was liver seen in 73.3% cases followed by gall bladder in 18.6% cases and 8.1% cases were in common bile duct.

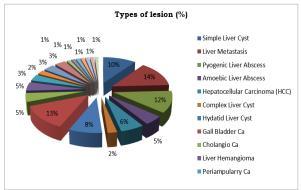

Fig.3: Shows the different types of hepatobiliary massess. Above fig.3, shows that maximum lesions were liver metastasis (13.9%) followed by gall bladder CA (12.8%) and pyogenic liver abscess (11.6%).

Table 1: Percentage of benign & malignant lesions detected by USG and CT

Final diagnosis	Total	USG	%	Total	CT	%
Benign	51	43	84.3	51	47	92.1
Malignant	35	29	82.8	35	31	88.6

[Table 1], shows that, out of 51 benign lesions, 43 found positive on USG while out of 35 malignant lesions, 29 found positive. Similarly, In CT, out of 51 benign lesions, 47 found positive on CT while out of 35 malignant lesions, 31 found positive.

Table 2: Comparison of USG $\&\, {\rm CT}$ In Assessment Of Hepatic Lesions.

Subjects	USG & CT	USG >	CT >	USG & CT intermediate
	Diagnosis		informative	intermediate
Pyogenic liver abscess	10	3	10	-
Amoebic liver abscess	4	1	1	-
Simple hepatic cysts	9	-	-	-
Complex hepatic cysts	2	-	-	1
Hepatocellular carcinoma (HCC)	5	-	2	-
Metastasis	12	3	4	-
Hydatid cyst	7	1	2	-
Hemangioma	4	-	2	-
Liver lacerations	3	-	3	-
Liver infarct	1	-	1	-
Polycystic liver	1	-	-	-
Hepatic adenoma	1	-	-	-

[Table 2] shows that out of 10 pyogenic liver abscesses USG was more informative in 3 cases. Out of 4 amoebic abscesses, CT was more informative in 1 case and USG in 1 case. Out of 2 complex hepatic cysts both USG and CT was intermediate. Out of 5 HCC, CT found efficient in 2 cases. Out of 12 metastasis, CT was effective in 4 cases and USG in 3 cases. In 1 hydatid case, USG was superior and 2 CT found to be superior. Out of 4 hemangioma, CT was effective in 2 cases. In 4 cases of liver lacerations and 1 liver infarct CT was effective. The difference was significant at P < 0.05.

Table 3: Compariosn of USG & CT In Assessment Of Biliary Lesions.

Variables	USG & CT		CT>	USG & CT
	Diagnosis	Infor-	Infor-	Interme-
		mative	mative	diate
Gall bladder CA	11	-	9	-
GB Polyp	2	1	1	-
Cholangio	4	-	3	1
carcinoma				
Ruptured gb wall	1	-	1	-
Periampillary ca	3	-	2	-
Emphysematous	1	-	-	-
Cholecystitis				
Chronic	1	-	1	-
cholecystitis				

[Table 3] shows that out of 11 gall bladder carcinoma, CT was more informative in 9 cases whereas in 1 cases of GB polyp both USG and CT was effective. In 1 GB polyp USG was informative. In 1 case of cholangiocarcinoma both USG and CT was intermediate.1 case of ruptured GB wall, 3 cases of periampullary CA and 1 case of chronic cholecystitis CT was superior. The difference was significant at P < 0.05.

Table 4: Final Diagnosis With USG and CT

Variables	Sensitivity	Specificity	PPV	NPV
USG	84.3	86.4	68.6	76
CT	92.4	94.6	96.2	92

[Table-4] shows that sensitivity of USG to detect hepatobiliary masses was 84.3% and specificity was 86.4%. Similarly, sensitivity of CT to detect hepato-biliary masses was 92.4% and specificity was 94.6%.

DISCUSSION

Focal liver and biliary tract lesions are common and include a variety of benign and malignant neoplasms, as well as congenital and acquired masses of inflammatory and traumatic nature. Evaluation of hepatobiliary lesions is a complex issue which is often the major focus of the cross sectional imaging study. In present study, age group 0-15 years had 3 patients, 15-30 years had 9, 30-45 years had 18 patients, 45-60 years had 44 patients, 60-75 years had 10 patients, 75-90 years had 2 patients. Maximum patients (44) were seen in 45-60 years of age group and minimum patients (2) were seen in 75-90 years age group. The mean age of patients was 49.51±26.21 years. There were 47 males and 39 females in the present study. These findings are similar to the study done by Jain G et al,[9] he found that out of a total 100 patients included for study, most patients were in age range of 41-60 years. Male: female ratio was 64:36. In present study common site was liver seen in 63 cases followed by gall bladder in 16 cases, 7 cases were in common bile duct. Hilendarov et al,[10] conducted a study in which a total of 123 lesions (70.28%) were located in the right lobe of the liver and 52 lesions (29.71%) were located in the left lobe. Nabanita D in their study found that the most common adjacent organs involved by carcinoma gall bladder were liver (90%) followed by duodenum (30%). The involvement of liver was under staged by USG in 7 cases (14%), duodenum in 5 cases (10%), colon 6 cases (12%) and pancreas in 2 cases (4%). In present study, 1 case of polycystic liver disease was diagnosed. Multiple cysts were seen in both lobes of liver on USG and CT. In a study conducted by Everson et al,[11] polycystic liver disease is genetically linked to protein kinase C substrate 80KH (PRKCSH). The cysts are more prominent in women. Hepatic cysts emerge after onset of puberty and dramatically increase in number and size in the child-bearing years of early and middle adult life. Although liver failure or complications of advanced liver disease are rare, some patients develop massive hepatic cystic disease and become clinically symptomatic.

We observed that out of 10 pyogenic liver abscesses, 9 had simple pattern on USG and 8 on CT, margins were distinct in 7 USG and 8 CT cases, texture was homogenous in 7 USG and 8 CT cases. In present study we found that out of 5 HCC, 4 had simple pattern in both USG and CT, margins were distinct in 2 cases on USG and 3 on CT, texture was homogenous in 2 cases on USG and 4 on CT. In a study conducted by Kumar et al [12], 50% HCC were hypoechoic on USG and 50% were heterogenous. CT scan showed 83% HCCs were heterogenous and 17% hypodense. 4 cases were hypoechoic on USG and 3 were hypodense on CT. In 12 cases of liver metastases, 8 had simple pattern on USG and 9 on CT, margins were distinct in 11 cases on USG and 12 on CT, texture was homogenous in 10 cases of USG and 11 cases of CT. In a similar study conducted by Sica et al,[13] most metastasis are revealed as low- to isoattenuating masses on CT. Depending on lesion size, the margins tend to be irregular and necrosis may be present, but margins can be sharp and well defined. Twelve cases on USG were hypoechoic and 13 on CT were heterogenous out of 13 gall bladder carcinoma, 9 had simple pattern on USG and 10 on CT, 12 had distinct margins on USG and 11 on CT.10 cases had homogenous texture on USG and 9 on CT, 10 cases on USG and 10 on CT were hyperechoic. Out of 9 simple liver cysts, 9 had simple pattern in USG and 8 on CT, margins were distinct in 9 cases on both USG and on CT, texture was homogenous in 8 cases on USG and 9 on CT. 8 cases were hypoechoic on USG and 9 were hypodense on CT. This is in agreement with study done by Kim et al.[14] We observed that out of 59 benign lesions, 50 were found positive on USG while out of 41 malignant lesions, only 33 cases were found positive on USG. CEUS provided a correct, specific diagnosis in 69/77 (90%) of the FLL, while SCT did so in 67/77 (87%). Jain G al found 233 focal liver lesions with 120 lesions being true benign and 113 lesions being true malignant. We

observed that out of 51 benign lesions, 43 were found positive on CT while out of 35 malignant lesions, 29 were found positive. Out of 10 pyogenic liver abscesses USG was more informative in 3 cases. Out of 5 HCC, CT was found efficient in 2 cases. Out of 12 metastasis, CT was effective in 4 cases and USG in 3 cases. In 1 hydatid case, USG was superior and 2 CT found to be superior. Out of 4 hemangiomas, CT was superior in 2 cases. In 3 cases of liver lacerations and 1 liver infarct CT was superior in diagnosis. Out of 11 gall bladder carcinoma, CT was more informative in 9 cases whereas in 1 case of GB polyp both USG and CT was effective. Jain G et al found sensitivity (%) of diagnosing benign lesions on USG was 94.44% and on CT was 97.43%, for malignant lesions it was 89% and 97% respectively. Judy et al,[15] found that the overall sensitivity and specificity of ultrasonography in detecting lesions were 91.90% and 69.20% with a positive predictive value of 89.40% and negative predictive value of 75%. In present study, sensitivity of USG to detect hepatobiliary masses was 84.3% and specificity was 86.4%. PPV was 68.6% and NPV was 76%. Kumar et al in their study showed the diagnostic accuracy of ultrasound in defining the level of obstruction was 86% as compared to 86% and 94.8% for CT scan and cholangiography, respectively. Similarly, we found that sensitivity of CT to detect hepatobiliary masses was 92.4% and specificity was 94.6%. PPV was 96.2% and NPV was 92%. Yoshimitsu et al,[16] reported an accuracy of 83-86% in diagnosing the local extent of carcinoma GB, but reported poor sensitivity for T1 lesions. In our study CT sensitivity and specificity for lesion characterization is comparable to study done by Catala et al,[17] which showed CT had sensitivity of 88% and specificity of 89% in diagnosing malignant lesions.

CONCLUSION

These findings that unenhanced ultrasound in conjunction with ancillary findings of color Doppler can be the initial modality of choice in evaluation of hepatobiliary masses and can guide the need for further investigation/intervention. CECT/Triphasic CT is a modality with high diagnostic accuracy and can serve as problem solving tool in cases with equivocal ultrasound findings.

REFERENCES

- Pons F, Llovet JM. Approaching focal liver lesions. Rev EspEnferm Dig 2004; 96:567-577.
- Abdel-Misih SR, Bloomston M. Liver Anatomy. Surgical Clinics of North America 2010; 90 (4):643-53Pons F. Llovet JM. Approaching focal liver lesions. Rev EspEnferm Dig 2004; 96: 567-577.
- Bali S, Kaur A, Kaur J, Kumar A, Sachayta, Singh J. Comparative evaluation of ultrasonography and computed tomography findings in focal hepatic masses. Int J Med Res Rev 2017;5 (01):03-14.
- Chen BB, Mukrani T, Shih TT, Sakamoto M, Matsui O, Choi BI et al. Novel Imaging Diagnosis for Hepatocellular Carcinoma: Consensus from the 5th Asia –Pacific Primary Liver Cancer Expert Meeting (APPLE 2014). Liver Cancer. 2015; 4 (4):215-27.
- Foucher J, Chanteloup E, Vergniol J, Castera L, Le Bail B, Adhoute X et al. Diagnosis of cirrhosis by transient elastography (FibroScan): a prospective study. Gut.;55 (3):403-8.
- Pathak SN, Seelan S. Gall bladder carcinoma: a review of common ultrasound findings in a high incidence region of north Bihar. Indian journal of applied research. 2018;7 (8).
 Horton KM, Bluemke DA, Hruban RH, Soyer P, Fishman EK. CT and MR
- Horton KM, Bluemke DA, Hruban RH, Soyer P, Fishman EK. CT and MR imaging of benign hepatic and biliary tumors. Radiographics. 1999 ;19 (2):431-51.
- Onishi H, Murakami T, Kim T, Hori M, Iannaccone R, Kuwabara M et al. Hepatic Metastases: Detection with Multi–Detector Row CT, SPIO-enhanced MR Imaging, and Both Techniques Combined. Radiology. 2006;239 (1):131-8.
- Jain G, Verma SR, Bansal R, Gupta PK, Garg V. Characterization of Focal Hepatic Lesions: A Comparative Study of Ultrasound versus Computed Tomography. IOSRJDMS 2016; 44-51.
- Hilendarov AD, Velkova KG, Deenichin GP. Preoperative Imaging Investigation of Pancreatic Cystic Neoplasms and Proposal of Diagnostic Algorithm for Therapeutic Behaviour. Ultrasound in Medicine and Biology. 2011; 37 (8): 135.
- Everson GT, Taylor MR, Doctor RB. Polycystic disease of the liver. Hepatology. 2004;40 (4):774-82.
- 12. Kumar PB, Hegde P, Kumar BNK . A Comparative Study of Ultrasound and CT findings in Focal Liver Lesions. Int J Biol Med Res. 2014; 5 (3): 4362-9.
- Sica GT, Ji H, Ros PR. CT and MR imaging of hepatic metastases. AJR Am J Roentgenol. 2000;174 (3):691-98.
- Kim BŠ, Ha HK, I.-J L, Kim JH, Eun HW, Bae IY et al. Accuracy of CT in local staging of gallbladder carcinoma. Acta Radiologica. 2002;43 (1):71-6.
- 15. Judy MK, Ganesh K, Praveen KJ, Prasad H, Chidananda M, Arun K. A

VOLUME - 9, ISSUE - 12, DECEMBER - 2020 • PRINT ISSN No. 2277 - 8160 • DOI : 10.36106/gjra

. . _

- Comparative Evaluation of USG and MRCP Findings in Biliary and Pancreatic Pathologies. IJCMR 2017; 4 (1): 77-83.
 Yoshimitsu K, Honda H, Shinoraki K, Aibe H. Helical CT of the local spread of carcinoma of the gallbladder: evaluation according to the TNM system in patients who underwent surgical resection. Amer J Roentgen 2002; 179: 423-8.
 Catala V, Nicolau C, Vilana R, Pages M, Bianchi L, Sanchez M et al. Characterization of focal liver lesions: comparative study of contrast-opheneod ultreaund neuroscience and temportum. Evapored enhanced ultrasound versus spiral computed tomography. European radiology. 2007;17(4):1066-73.