



## POLYEMBOLOKOILAMANIA- A BIZARRE CASE SERIES

**Dr. Hridaynath Desai**

MBBS, M.S., F.I.A.G.E.S, F.M.A.S., F.A.L.S., F.I.S.C.P, F.I.C.S.(USA), F.A.C.S (USA) Head of Department, Department of General Surgery, NAMO Medical Education and Research Institute and Shri VinobaBhave Civil Hospital

**ABSTRACT**

Polyembolokoilamania refers to insertion of foreign object in one or more than one natural orifice of human body (Rectal, Vaginal, penile, urethral insertion) usually stemming from sexual gratification(2). The cases of polyembolokoilamania are not unknown however owing to the judgemental outcome, seldom this patient come to health officers for treatment.

**KEYWORDS :****CASE SERIES NO 1**

Presenting a case of 23 years old unmarried male, labourer by occupation in construction firm came with hematuria since 3 days and foreign body latching out of penis since 3 days. On detailed history, the patient gave similar history of foreign body insertion atleast 5 times in the same year with self retrieval without any complications. Further, the patient denied any substance abuse. The patient shyly explained the cause stemming from sexual gratification obtained while inserting the foreign body. He denied any active neurovegetative symptoms of depression, denied any history of diabetes, asthma, hypertension. Vitals recorded were within normal limit. Sonography revealed long tubular structure extending from penis all the way into base of bladder with coils wound around at the base of bladder. Following consultation with a urologist, a decision to operate for the same was made.



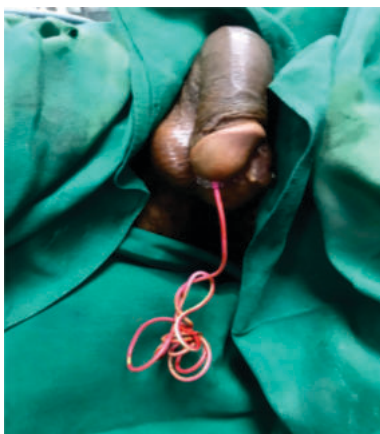

Decision of cystoscopic retrieval was made. Cystoscope was inserted and an attempt to retrieve the wire was made. However due to extensive coiling and adhesions to the urethra, cystoscopic retrieval failed. Following are some captures obtained while performing cystoscopy.



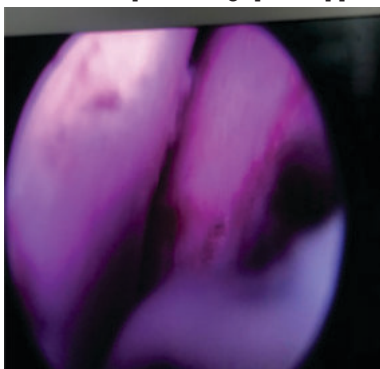

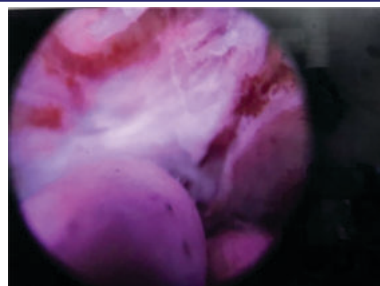

An infrascrotal incision was given, a small slit was made in urethra, an initial attempt to retrieve the wire in its entirety was attempted but failed due to too much coiling. The foreign body was cut into half, the proximal end removed via urethral incision and the distal end through penis. The entire procedure was uneventful with an estimated blood loss of 200ml and a suprapubic catheterization was done.



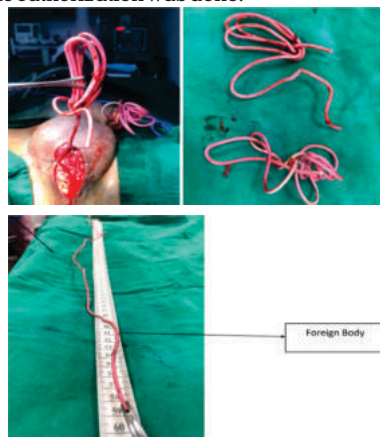

Hematuria persisted for 2 days following which it started resolving on Day 3.

Check dressing was done on 3<sup>rd</sup> day- Clean dressing.

The patient was kept admitted for 4 days and was eventually discharged on day 4 with suprapubic catheter.



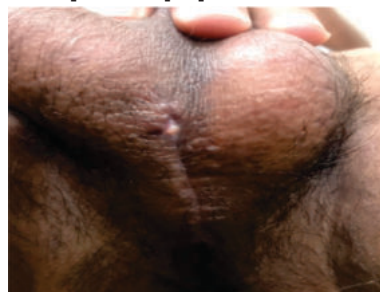

The patient was regular to follow up and the suprapubic catheter was removed on Day 14 after surgery.

#### **CASE SERIES NO 2-**

A 55 years old male came to emergency with foreign body insertion since 2 days.

Upon detailed history, the patient revealed that he accidentally inserted the foreign body into the anus.

The patient had consulted a private hospital and an approach to retrieve it anally was made but was unsuccessful.

Vitals were recorded and the patient was posted for emergency surgery.

Upon per rectal examination, the base of the foreign body was palpated with no other obvious external abnormality.

Through diligent traction and utmost care, the foreign body was grasped with an ovum forceps and retrieved anally.



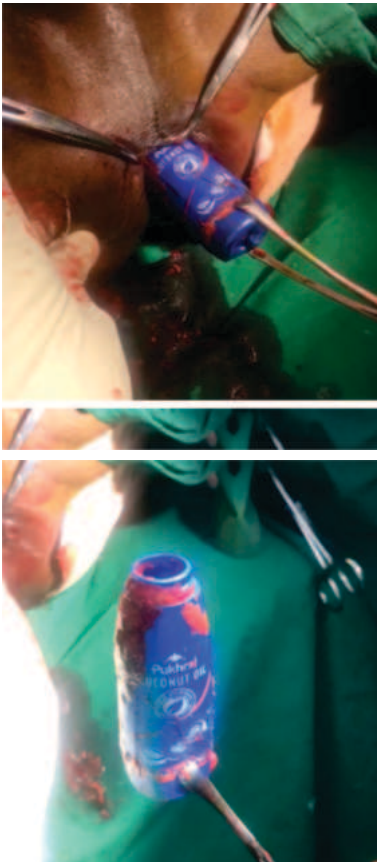

The foreign body was none other than Coconut Oil Bottle measuring 11cmX5cm.

The patient was kept under observation for 2 days.

The patient passed stools comfortably without any bleed or any other complaints and was discharged on Day 3 after psychiatric consult.

#### **Consent**

Verbal consent to describe the case for publication has been obtained from the patient's guardian.

#### **Conflicts of Interest**

The authors declare there are no conflicts of interest regarding the publications of this paper.

#### **REFERENCES**

1. J. C. Forde, R. G. Casey, and R. Grainger, "An unusual penpal: case report and literature review of posterior urethral injuries secondary to foreign body insertion.," *The Canadian Journal of Urology*, vol. 16, no. 4, pp. 4757-4759, 2009.
2. B. T. Unruh, S. H. Nejad, T. W. Stern, and T. A. Stern, "Insertion of foreign bodies (polyembolokoilamania): Underpinnings and management strategies," *Primary Care Companion to the Journal of Clinical Psychiatry*, vol. 14, no. 1, 2012.