Original Research Paper



Orthopaedics

STUDY ON RADIOLOGICAL OUTCOME OF TUBERCULOUS SPONDYLODISCITIS TREATED BY POSTERIOR STABILIZATION

Dr. K Senthil Kumar

M S Ortho Assistant Profesor Department Of Orthopaedics Madurai Medical College

Dr. R. Karthik Raja*

M.S ortho Assistant Professor, Department Of Orthopaedics Madurai Medical College *Corresponding Author

ABSTRACT untreated vertebral tuberculosis results in neurological complication, chemotherapy remains main stay of treatment in tuberculosis spine. Laminectomy for TB spine results in spine destabilization and worsening of neurological deficit. Radical debridement and anterior column reconstruction was gold standard surgical procedure but this procedure involves thoracotomy and large volume of blood loss, and morbidity and mortality associated with this procedure is high This study is done to evaluate the radiological outcome of Tuberculous spondylodiscitis treated with chemotherapy and posterior stabilization. This study is prospective observational study involving a case series of 22 pt with Tuberculous spondylodiscitis who presented in spine out patient department Madurai medical college during the year may 2016 to may 2017. In our study we followed the patient for 2 year there was a statistically significant change in measures of COBB's angle, Posterior instrumentation is justified by the fact that posterior elements are relatively healthier when compared to the vertebral body. Our prospective observational study on surgical management by posterior stabilization for spinal TB with chemotherapy concluded that the posterior only procedure obtained better radiological outcome.

KEYWORDS: tuberculosis, spinal TB, posterior stabilization, functional outcome

1. INTRODUCTION:

Spinal tuberculosis is a destructive form of tuberculosis. It accounts for approximately half of all cases of musculoskeletal tuberculosis. Spinal tuberculosis is more common in children and young adults. The incidence of spinal tuberculosis is increasing in developed nations. Genetic susceptibility to spinal tuberculosis has recently been demonstrated. Characteristically, there is destruction of the intervertebral disk space and the adjacent vertebral bodies, collapse of the spinal elements, and anterior wedging leading to kyphosis and gibbus formation. The thoracic region of vertebral column is most frequently affected. Formation of a 'cold' abscess around the lesion is another characteristic feature. The incidence of multi-level noncontiguous vertebral tuberculosis occurs more frequently than previously recognized. Common clinical manifestations include constitutional symptoms, back pain, spinal tenderness, paraplegia, and spinal deformities. For the diagnosis of spinal tuberculosis magnetic resonance imaging is more sensitive imaging technique than x-ray and more specific than computed tomography. Magnetic resonance imaging frequently demonstrates involvement of the vertebral bodies on either side of the disk, disk destruction, cold abscess, vertebral collapse, and presence of vertebral column deformities. Neuroimaging-guided needle biopsy from the affected site in the center of the vertebral body is the gold standard technique for early histopathological diagnosis. Antituberculous treatment remains the cornerstone of treatment. Surgery may be required in selected cases, e.g. large abscess formation, severe kyphosis, an evolving neurological deficit, or lack of response to medical treatment Vertebral tuberculosis is most common form of tuberculosis and it accounts for 50% of all skeletal tuberculosis .untreated vertebral tuberculosis results in neurological complication. chemotherapy remains main stay of treatment in tuberculosis spine. Laminectomy for TB spine results in spine destabilization and worsening of neurological deficit. Radical debridement and anterior column reconstruction was gold standard surgical procedure .but this procedure involves thoracotomy and large volume of blood loss. and morbidity and mortality associated with this procedure is high

2.AIM OF THE STUDY

This study is done to evaluate the radiological outcome of Tuberculous spondylodiscitis treated with chemotherapy and posterior stabilization.

3. MATERIALAND METHODS Study design

This study is prospective observational study involving a case series of 22 pt with Tuberculous spondylodiscitis who presented in spine out patient department Madurai medical college during the year may 2016 to may 2017

Inclusion/exclusion criteria

Inclusion criteria

All Tuberculous spondylodiscitis pt in the age group 20 to 60 with incomplete neurological deficit or cobbs or angle >20 *, or vertebral body collapse or destruction >30%

Exclusion criteria

Patient unfit for surgery, multiple vertebral Tuberculous osteomyelitis sparing more than 3 vertebra or multiple level involvement, multi drug resistant tuberculosis.

Diagnosing criteria

Patient was initially evaluated with X ray of spine, Hb Total count ,Differential count, ESR, CRP. sputum for AFB. GeneXpert assay of sputum, MRI OF SPINE Diagnosis was confirmed by C arm guided Transpedicular biopsy of involved vertebra.

Procedure

Through posterior approach pedicle screw of appropriate size and length as measured on CT inserted proximally and distally for two vertebra above and below one side the pedicle screw is connected to rod on other side. involved vertebra pedicle removed. Through trans pedicular approach granulation removed ,the cavity is filled with morselized bone graft with or with out cage. kyphotic deformity correction done other side pedicle screw connected to titanium rod post operatively pt mobilized with hyperextension brace for 3 month. Anti Tuberculous chemotherapy continued for one year with intensive phase for 3 month and continuation phase for 9 month

Outcome measure/follow up

pt evaluated neurologically clinically serologically 3 month 6 month 9 month 12th month and 2 year

TABLE NO 1: RADIOLOGICAL PARAMETERS

Parameters	Mean	Std.	Median	IQR	Minim	Maxim
		Deviation			um	um
COBB's Angle at	29.4	10	31.00	14	10	46
Pre op						
COBB's Angle at1	14.05	5.854	15.00	7	3	21
year follow up						
COBB's Angle at 2	14.16	5.646	15.00	7.5	3	21
years follow up						

Table No 2: Comparison Of Preoperative And Postoperative Cobb's Angle Over A Period Of Time

	Mean Rank	Median	p value
COBB's Angle at Pre op	3.00	30.00	
COBB's Angle at1 year follow up	1.47	15.00	0.001**
COBB's Angle at 2 years follow up	1.53	15.00	

There was a statistically significant difference in median Pre OP and repeated measures of post OP COBB's angle, $\chi 2(2) = 35.382$, p = 0.001

Statistical analysis

Statistical analysis were performed with IBM SPSS version 16(SPSS Inc., Chicago, IL). Descriptive statistics was computed. The results were presented as mean, standard deviation median and inter quartile range for continuous data and as frequency and percentages for categorical data. Data were tested for normality using Shapiro wilks normality test. Since the data levels were skewed, Preoperative and postoperative measurements at various intervals based on levels of lesion were compared using Mann whitney U test. The results were considered significant with p value less than 0.05

Figure No 1: Pre Op And Post Op - Cobb Angle

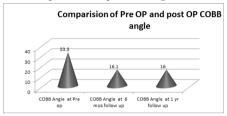

The non parametric Friedman test was used to compare median VAS scores, ESR values, COBB's angle measured at various occasions. A post hoc Wilcoxon signed rank test was used for pair wise comparison at all possible combinations to examine where the differences actually occur. Thus it is a multiple comparison bonferroni correction [p value/no.of. wilcoxon test used] has been done Post hoc analysis with Wilcoxon signed-rank tests was conducted with a Bonferroni correction applied (0.05/3), resulting in a significance level set at p < 0.016.

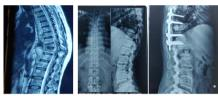

4.OBSERVATION AND RESULTS

In our study we followed the pt for 2 year there was a statistically significant change in measures of , COBB's angle till one year follow up and the first year values remain static at $2^{\rm nd}$ year follow up ,. But ESR values significantly decreases in each follow up at pre OP, at 1 year and 2 years (p<0.001**) there was significant improvement in neurological status with in one year .20 out of 22 pt become ambulant at the end of 2 year

5.DISCUSSION

The advent of pedicle screw instrumentation allowed spine surgeons to opt for posterior-only surgery. It avoids hazards of violating the thoracic or abdominal cavities. Though Spinal TB is associated with osteopenia . Posterior instrumentation is justified by the fact that posterior elements are relatively healthier when compared to the vertebral body . Titanium implant is associated with poor biofilm formation and hence instrumentation is justified even in active infection. Whether the anterior approach is superior to the posterior approach is still debatable among surgeons. Our prospective observational study on surgical management by posterior stabilization for spinal TB with chemotherapy concluded that the posterior only procedure obtained better radiological outcomes .

6.CONCLUSION

Tuberculosis is major public health problem in developing country .ATT remains main stay of treatment in tuberculosis including osteo articular tuberculosis. In case of spinal tuberculosis chemotherapy alone is associated with poor results, due to destruction of anterior column and instability, and hence debridement and anterior column reconstruction and anterior stabilization with chemotherapy gives better result than chemotherapy alone.but this procedure is associated large volume of blood loss.intensive care.complication,mortality and morbidity where as posterior stabilization with transpedicular decompression and anterior column reconstruction through posterior approach gives promising results

7.REFERENCES:

- Suppl 4:587-93.
- Jain AK. Tuberculosis of the spine: a fresh look at an old disease. J Bone Joint Surg Br 2010;97:905-13
- Lee SH, Sung JK, Park YM. Single-stage transpedicu¬lar decompression and posterior instrumentation in treatment of thoracic and thoracolumbar spinal tu¬berculosis: a retrospective case series. J Spinal Disord Tech 2006;19:595-602.
- Zhang HQ, Li JS, Zhao SS, et al. Surgical manage¬ment for thoracic spinal tuberculosis in the elderly: posterior only versus combined posterior and anterior approaches. Arch Orthop Trauma Surg 2012;132: 1717-23.