



MALIGNANT FIBROUS HISTIOCYTOMA OF SHOULDER MASQUERADING AS ADHESIVE CAPSULITIS

Orthopaedics

Dr. Kushwanth

M.S (Orthopaedics)post Graduate, Department Of Orthopaedics, Sree Balaji Medical College And Hospital, Biher, NO.7,C.L.C Works Road, Chromepet, Chennai-600044.

Dr. Srinivasan*

Associate Professor, Department Of Orthopaedics, Sree Balaji Medical College And Hospital, Biher, NO.7, C.L.C Works Road, Chromepet, Chennai -600044.
*Corresponding Author

KEYWORDS

Malignant primary bone tumour, Malignant fibrous histiocytoma.

INTRODUCTION:

Malignant fibrous histiocytoma (MFH) is a rare malignant primary bone tumour that contains a mixture of fibrogenic cells that are histologically similar to histiocytes. Histologically MFH appear as large multi-nucleated malignant cells, with abundant cytoplasmic nuclei.

Incidence: MFH constitutes less than 2% of all primary malignant bone tumours. Common in males.

A number of histological subtypes have been described including^(1,2)

- storiform-pleomorphic: most common 50-60%
- myxoid: 25%, myxofibrosarcoma
- inflammatory: 5-10%
- giant cell: 5-10%
- angiomatoid

Location: distal femur (most common) > proximal tibia > proximal humerus (rare).

CASE REPORT:

A 42 year old man was referred to us with sudden onset of left shoulder pain. Initially he was diagnosed with a rotator cuff tendinopathy for which he received conservative treatment. After a short duration, he was involved in a road traffic accident, which aggravated the symptoms. Roentgenography of left shoulder was done, which showed a destructive lesion at metaphysis with cortical breach noted in the medial aspect of humeral surgical neck. Further anatomic imaging showed an aggressive tumor mass in the proximal diaphysis of humerus involving the humeral head and adjacent soft tissues. Lab parameters were normal and distant metastasis were ruled out. Biopsy was done and it showed a "High grade pleomorphic sarcoma". Patient received a course of chemotherapy, following which he underwent an en block resection of the tumor. Intra op specimen was sent for histopathological examination and it confirmed the diagnosis of "MALIGNANT FIBROUS HISTIOCYTOMA".

CONCLUSION:

Treatment for MFH is similar to that of Osteosarcoma which involves chemotherapy followed by surgical removal of the tumour. Prognosis is determined by the grade of tumour and the stage in which the patient presents to us. In general, poorer prognosis is associated with stage III or stage IV disease⁽⁵⁾ A tumour located superficially in the subcutaneous tissues of the distal extremity, and measuring less than 5 cm, has a 5-year survival of 80%, whereas a proximal large (>5 cm) and deep tumour has a 5-year survival of 55%⁵. Other associated factors for a poorer prognosis are Age more than 60 years, Tumor over 5cms in size, Distant metastasis and Local recurrence. Low grade tumors such as grade I and grade II, usually respond well to surgery and has good prognosis and reasonably well functional outcome.

IMAGES:



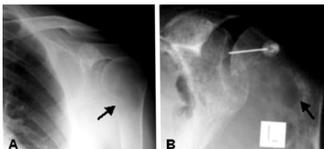

Image A & B: Roentgenography of Left shoulder shows -> Destructive lesion at metaphysis of the proximal humerus with cortical breach noted in the medial aspect of humeral surgical neck.

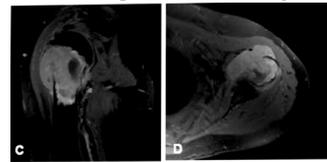

Image C & D: MRI of Left shoulder shows -> aggressive tumor mass in the proximal diaphysis of humerus involving the humeral head and adjacent soft tissues

MRI is the modality of choice for assessing soft tissue sarcomas, as it is best able to locally stage a tumour.

These tumours are typically relatively well circumscribed, located within or adjacent to muscle, exerting a positive mass effect on surrounding structures due to their (usual) large size at presentation.

- **T1**
- intermediate (to low) signal intensity, similar to adjacent muscle^(3,4)
- heterogeneity if haemorrhage, calcification, necrosis, myxoid material present
- prominent enhancement of solid components
- **T2**
- intermediate to high signal intensity
- heterogeneity if haemorrhage, calcification, necrosis, myxoid material present.

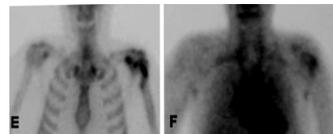

Image E & F: Bone scan shows -> Tumor involving Left Proximal Humerus without metastasis.

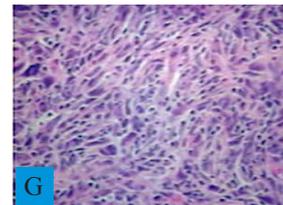

Image G : Microscopic image shows -> Tumor tissue composed of large bizarre multinucleated cells with foamy cytoplasm, with delicate capillary vasculature. In areas, there is spindle cells with storiform pattern along with mixed inflammatory cells. Scattered pleomorphic pseudo-lipoblasts are seen.

REFERENCES:

1. Ahlén J, Enberg U, Larsson C et-al. Malignant Fibrous Histiocytoma, Aggressive Fibromatosis and Benign Fibrous Tumors Express mRNA for the Metalloproteinase Inducer EMMPRIN and the Metalloproteinases MMP-2 and MT1-MMP. *Sarcoma*. 2001;5 (3): 143-9.
2. Kumar V, Abbas AK, Fausto N et-al. Robbins and Cotran pathologic basis of disease. W B Saunders Co. (2005) ISBN:0721601871.
3. Meyers SP. MRI of bone and soft tissue tumors and tumorlike lesions, differential

- diagnosis and atlas. Thieme Publishing Group. (2008) ISBN:3131354216.
4. Manaster BJ, Disler DG, May DA et-al. Musculoskeletal imaging, the requisites. Mosby Inc. (2002) ISBN:0323011896.
 5. Skinner HB. Current diagnosis & treatment in orthopedics. McGraw-Hill Medical. (2003) ISBN:0071387587
 6. Karki B, Xu YK, Wu YK, Zhang WW. Primary malignant fibrous histiocytoma of the abdominal cavity: CT findings and pathological correlation. (2012) World journal of radiology. 4(4): 151-8.