



CLINICAL STUDY OF OUTCOME OF ILIZAROV FIXATOR IN INFECTED NONUNION TIBIA

Orthopaedics

Dr. Shailesh kumar Senior Resident,deptt of orthopaedics,I.G.I.M.S.Patna.

Dr. kumar Nitesh Senior Resident,deptt of orthopaedics,I.G.I.M.S.Patna.

Dr. Shanawaz Hussain Senior Resident,deptt of orthopaedics,I.G.I.M.S.Patna.

Dr. Bimlesh Kumar Bimal* Senior Resident,deptt of orthopaedics,I.G.I.M.S. Patna. *Corresponding Author

ABSTRACT

Background: Tibia is the most common long bone fractured due its vulnerable subcutaneous location and most often associated with acquired complications of delayed union or non-union due to infection. Amongst the various treatment options to treat them, the Ilizarov external fixator application is considered superior due to its multiple advantages. The objective of this study was to analyse the role of Ilizarov fixation in infected tibial non-union, as well as to assess bony union and associated functional outcomes. **Materials and Methods:** A retrospective review was conducted the Total of fifty-one patients with tibial non-union associated with infection who treated with the Ilizarov fixator were included in the study. Patient records were reviewed for union of bone, bone and functional outcomes and complications. **Conclusion:** Ilizarov fixator is better suited for infected non-union of tibia because it can provide a stable mechanical environment, bone transport, correct deformities, and enable weight bearing and hence we recommend its use for the same.

KEYWORDS

non-union of tibia, infection, Ilizarov technique, bony union

INTRODUCTION

The incidence of complex and compound fractures of long bones is on an increasing trend due to increasing number of high energy trauma events in recent times. Tibia is the most common long bone fractured due its vulnerable subcutaneous location. Delayed union and non-union due to infection are some of the commonly acquired complications. Non-union is more common in tibia fractures compared to other bones of the body.

Additionally, non-union of fracture is often complicated by other coexisting problems, such as persistent infection, loss of soft tissues and bone, limb length discrepancy and limb deformity. Infected tibial non-union has always posed a challenge for orthopaedic surgeons. There are different options available for the management of chronic diaphyseal infections associated with non-union which include extensive debridement with local soft-tissue rotational flaps, packing the defect with antibiotic cement beads, Papineau-type open cancellous bone grafting, tibiofibular synostosis, free microvascular soft-tissue and bone transplants and the Ilizarov method. The Ilizarov method has certain advantages as it can overcome most of the difficulties; it can compensate for bony defects, allow for bony union through bone histogenesis as well as eliminate infection.

The primary aim of this study was to analyse the role of Ilizarov fixation in infected tibial non-union, as well as to assess infection rates, bony union, functional outcomes and associated complications.

MATERIALS AND METHODS

Study site- Deptt of orthopaedics in Indira Gandhi institute of medical sciences patna, one patients treated for infected non-union of tibia with Ilizarov technique were reviewed retrospectively. Inclusion criteria for the study were tibial non-union of minimum duration of six months and infection at the site of non-union with an additional criterion of either a bone defect of more than 2.5cm or an attempt to attain bony union that failed to heal following an intervention, for an example by doing exchange nailing or bone grafting. Tibial non-union not associated with infection and infected fractures of less than six months duration were excluded from study. All procedures were performed by fellowship trained surgeons with at least three years experience in Ilizarov application.

Demographic details, the cause of initial injury, number of previous operations, the type of previous internal or external fixation and the organisms isolated were noted. Non-union was classified according to the infection being either active or quiescent, and the amount and

extent of bone loss. Peri-operative complications were assessed and the details for any additional procedures were compiled using a proforma.

The initial treatment of the fracture had been open reduction and internal fixation (ORIF) in 17 patients, external fixation in 14 patients, intramedullary nailing in 11 patients, and cast application in seven patients. Two patients with Ilizarov application as the primary choice of treatment for the fracture had presented with development of non-union. The mean number of previous surgeries was two (range: 0-14).

The patients were positioned supine on a radiolucent table. Ilizarov fixator was assembled with respect to patient's limb length, site of infected non-union and functional status of the ankle and knee joints. Following this, the incision, the scope of resection and the pre-selected osteotomy site were marked to complete the preparation for surgery.

The assembled Ilizarov fixator was applied at the tibial shaft in a manner that the Ilizarov rings were positioned on the proximal and distal fragments parallel to the respective joints and the pins were inserted into the same plane keeping them perpendicular to the mechanical axis of the tibia under image intensifier control. This step was very critical for the procedure and failure to perform it before resection of the infected bone could result in the reduction becoming very difficult due to loss of reference object. The operative incision was then made in accordance with the incision marked beforehand. organisms. Full weight bearing using crutches and isometric exercises as well as those for range of motion were encouraged from the first post-operative day. The latency period prior to bone transport was 5-7 days, while the distraction rate was 0.25mm per 6 hours. After completion of bone transport, the tibia docked ends were compressed by 0.25mm per day to provide full contact until the patient felt pain at the docking site.

Time for external fixation and bone transport, external fixation index and any observed complications were recorded. Radiographs were repeated and analysed every two weeks during the distraction period and every month during the consolidation period. The pre- and post-operative radiographs and at final follow-up of two patients treated are shown in Figures 1 and 2. Removal of Ilizarov fixator was planned when there was evidence of solid docking site union and the regenerated area had at least three complete cortices. Objective evaluation of bone and functional results were done using Association for the Study and Application of the Method of Ilizarov (ASAMI) classification⁸.

RESULTS

A total of fifty-one patients were included in the study. Mean age of the study population was 45.65 ± 16.69 years. Forty-one patients (80%) were males and 10 patients (20%) females. Mean follow-up period was 36.84 months (range: 3-45 months) while the mean Ilizarov fixator time was ten months. Road traffic accident was the most common mechanism of injury in patients presenting with tibial non-union followed by fall, gunshot and blast injury (Table I).

Cultures were positive in 27 patients (54%) and staphylococcus aureus was the most common organism isolated (Table II). Single organism was grown on cultures from 21 patients whereas two patients had cultures with growth of two organisms and four patients with three organisms.

Fourty-nine patients were able to bear weight till the last follow-up while only one patient had difficulty in weight bearing. One patient unfortunately had to undergo amputation because of non-union and sepsis. Out of all the patients, 13 patients still complained of pain on weight bearing whereas 38 patients were free of pain at the time of their last follow-up. The mean bone defect was 3.5 (range: 2-5) cm. The mean external index was 60 days/cm (range: 45-120days/cm). Eight patients had soft tissue defect that require soft tissue coverage. In seven patients local flap were used while free flap was used in one patient. The mean surgical time was 180 minutes (range: 120-300minutes). Pre-operative limb length discrepancy was present in 30 patients which was corrected in 23 patients, while seven patients had residual limb length discrepancy, of whom five had less than 2cm leg length discrepancy.

Table I: Mechanism of initial injury

Mechanism of initial trauma	Frequency	Percentage
Road traffic accident	33	64.7%
Fall form height	10	12.62%
Gun shot	6	8.73%
Blast injury	2	3.9%

Table II: Organisms isolated from culture

Organisms (n=27)	Number	
Staphylococcus aureus	17	(33.3%)
Escherichia coli	3	(5.9%)
Pseudomonas aeruginosa	6	(11.8%)
Proteus mirabilis	1	(2.0%)

Table III: Complications observed after ilizarov

Complications	Frequency	
Pin track infection	9	(17.6%)
Non-union	2	(3.9%)
Wire loosening/broken	2	(3.9%)
Re-infection	1	(2.0%)
Leg abscess	1	(2.0%)
Schanz Screw broken	1	(2.0%)
Septic arthritis	1	(2.0%)
Limb length discrepancy	7	(14.2%)

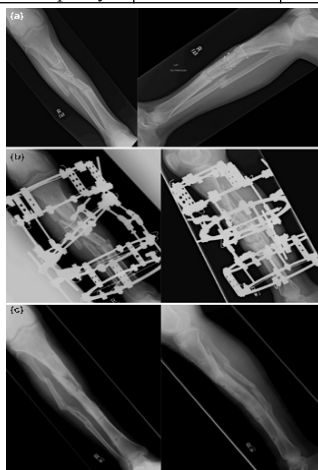

Fig. 1: Radiographs of Patient 1. (a) Pre-operative antero- posterior and lateral views showing tibial non-union. (b) Post-operative antero-posterior and lateral views after Ilizarov application. (c) Antero-

posterior and lateral views at the time of final follow-up showing bony union.

Fig. 2: Radiographs of Patient 2. (a) Pre-operative antero- posterior and lateral views showing tibial non-union. (b) Post-operative antero-posterior (top row) and lateral (bottom row) views after Ilizarov application. (c) Antero- posterior and lateral views at final follow-up showing bony union.

DISCUSSION

Managing non-union with large bony defects can be a challenging problem for orthopaedic surgeons. There are multiple ways of treating them, for instance, with ring fixators, modified arbeitsgemeinschaft für osteosynthesefragen (AO) fixators or specialised intramedullary nails. However, for complex non-unions (defect >4cm) it is seen that Ilizarov fixator provides a more superior method of treatment⁹.

This is the largest retrospective study from Pakistan thusfar regarding the treatment of infected non-union of tibia by the Ilizarov method. We used the ASAMI score to analyse the effectiveness of Ilizarov method in treating such cases. The excellent and good rates of bone result using the ASAMI score came out to a total of 80% (41/51) while that of the functional outcome was 88% (45/51). These values are comparable to the results of the study done by Yin et al¹⁰. In our study, the functional result was better than the bone result differing from most studies of this kind such as Magadam et al and Farmanullah et al, both of which had a better bone score than the functional score (76%>60% and 58.9%>56.9% respectively)^{11,12}. A previous study also demonstrated a similar result as ours with a better functional score than the bone score (64%>60.8%)¹³. This difference could be attributed to the functional score being dependent on a variety of other factors including the patient's pain threshold and the conditions of the muscles, bones and joints⁹. More than 96% of the patients achieved bone union while recurrence of infection was observed only in one patient. Similar results were shown in a study conducted by Xu et al in which 100% of the patients achieved union while none of the patients developed deep infection as a complication of using Ilizarov technique for infected non-unions of the tibia¹⁴.

The patients who underwent multiple procedures before Ilizarov application and had a higher time interval between initial trauma and Ilizarov application had less favorable outcomes as opposed to those who underwent a single surgery before the Ilizarov technique and had less time duration between initial injury and Ilizarov application. Previous research also showed that increased interval between injury and surgical intervention resulted in higher rates of infection¹⁵. On the other hand, there have been multiple studies that contradict this rule such as an extensive literature review done by Crowley et al which suggested that the 6-hour rule between injury and surgical intervention needs to be re-evaluated¹⁶.

Pin site infection usually occurs in areas where there is a greater range of motion and high stress. A recent study by Ceroni et al suggested that excessive movement at the fixator pin-bone interface leads to pin site irritation and infection¹⁷. In our study, pin site infection occurred in nine patients and was managed by changing the dressing regularly. Such daily pin site care plays an important role in the treatment of pin

site infections¹⁸.

For Ilizarov external fixation, previous recommendations included use of wires with diameter of 2mm and tension between 1,000-2,000 N. It has been shown that rigid fixation can be attained with the use of four such wires each in the proximal and distal ends of fracture. This can in turn create a stable biomechanical environment for bone formation and therefore bone union. However, due to excessive fatigue, the steel wires can break during the middle or later stages of bone transport and mineralisation¹⁴. Two such cases of wire breakage were also observed in this study, but, as the callus in both cases had almost reached the late mineralisation phase, there was no need to change the wire in both cases.

Non-union occurred in two of our patients with one of them undergoing amputation even after multiple procedures. Thus, Ilizarov failure was seen in two cases in our group. This failure rate was similar to that of Yin et al with malunion being seen in 7% and limb amputation in 4% of the patients¹⁰. One patient had reinfection which was treated with radical debridement and antibiotics while one patient developed septic arthritis of the knee and underwent arthrotomy, improving after the intervention. A randomised clinical trial conducted by Peres et al also showed arthrotomy to be an effective method for dealing with septic arthritis¹⁹.

All in all, in infected non-union of the tibia, union can be achieved only after control of local infection, removal of necrotic tissue from the nidus and a creation of a stable biological and biomechanical environment. The current study proves the effectiveness of Ilizarov technique for treatment of infected tibial non-union even in developing countries like Pakistan where there is considerable lack of resources and expertise. Despite the shortcomings of a resource constrained setting, success rate and complications are comparable to international literature reports.

CONCLUSION

Ilizarov external fixator is better suited for infected non-union of tibia because it can provide a stable mechanical environment, transport bone, correct deformities, and enable weight bearing during the course of treatment. We therefore recommend the use of Ilizarov external fixator for infected non-union of tibial fractures due to its high success rates and because it offers an opportunity to salvage the limb without eventually going for amputation. However, patient discomfort due to long-lasting treatment duration, is one of the key disadvantages of this treatment modality.

REFERENCES

1. Pal CP, Kumar H, Kumar D, Dinkar KS, Mittal V, Singh NK. Comparative study of the results of compound tibial shaft fractures treated by Ilizarov ring fixators and limb reconstruction system fixators. *Chin J Traumatol*. 2015; 18(6): 347-51.
2. Dendrinos GK, Kontos S, Lyritis E. Use of the Ilizarov technique for treatment of non-union of the tibia associated with infection. *J Bone Joint Surg Am*. 1995; 77(6): 835-46.
3. Jain AK, Sinha S. Infected nonunion of the long bones. *Clin Orthop Relat Res*. 2005; (431): 57-65.
4. Selhi HS, Mahindra P, Yamin M, Jain D, William Jr G, Singh J. Outcome in patients with an infected nonunion of the long bones treated with a reinforced antibiotic bone cement rod. *J Orthop Trauma*. 2012; 26(3): 184-8.
5. Fitzgerald RH, Ruttle PE, Arnold PG, Kelly PJ, Irons GB. Local muscle flaps in the treatment of chronic osteomyelitis. *J Bone Joint Surg Am*. 1985; 67(2): 175-85.
6. Lortat-Jacob A, Lelong P, Benoit J, Ramadier JO. Complimentary surgical procedures following treatment of non-union by the Papineau method (author's transl). *Rev Chir Orthop Reparatrice Appar Mot*. 1980; 67(2): 115-2.
7. Meleppuram JJ, Ibrahim S. Experience in fixation of infected non-union tibia by Ilizarov technique - a retrospective study of 42 cases. *Rev Bras Ortop*. 2017; 52(6): 670-5. doi: 10.1016/j.rboe.2016.11.008
8. Paley D, Catagni MA, Argnani F, Villa A, Benedetti GB, Cattaneo R. Ilizarov treatment of tibial nonunions with bone loss. *Clin Orthop Relat Res*. 1989; (241): 146-65.
9. Inam M, Saeed M, Khan I, Durrani A, Satar A, Arif M. Outcome of ilizarov fixator in tibial non-union. *J Pak Med Assoc*. 2015; 65(11 Suppl 3): S94-9.
10. Yin P, Zhang L, Li T, Zhang L, Wang G, Liu J, et al. Infected nonunion of tibia and femur treated by bone transport. *J Orthop Surg Res*. 2015; 10: 49.
11. Magadum MP, Basavaraj Yadav CM, Phaneesha MS, Ramesh LJ. Acute compression and lengthening by the Ilizarov technique for infected nonunion of the tibia with large bone defects. *J Orthop Surg (Hong Kong)*. 2006; 14(3): 273-9.
12. Farmanullah, Khan MS, Awais SM. Evaluation of management of tibial non-union defect with Ilizarov fixator. *J Ayub Med Coll Abbottabad*. 2007; 19(3): 34-6.
13. Fleming B, Paley D, Kristiansen T, Pope M. A biomechanical analysis of the Ilizarov external fixator. *Clin Orthop Relat Res*. 1989; (241): 95-105.
14. Xu K, Fu X, Li YM, Wang CG, Li ZJ. A treatment for large defects of the tibia caused by infected nonunion: Ilizarov method with bone segment extension. *Ir J Med Sci*. 2014; 183(3): 423-8.
15. Kindsfater K, Jonassen EA. Osteomyelitis in grade II and III open tibia fractures with late debridement. *J Orthop Trauma*. 1995; 9(2): 121-7.
16. Crowley DJ, Kanaakaris NK, Giannoudis PV. Irrigation of the wounds in open fractures. *J Bone Joint Surg Br*. 2007; 89(5): 580-5.
17. Ceroni D, Grumetz C, Desvachez O, Pusateri S, Dunand P, Samara E. From prevention of pin-tract infection to treatment of osteomyelitis during paediatric external fixation. *J Child Orthop*. 2016; 10(6): 605-12. doi: 10.1007/s11832-016-0787-8

18. Kazmers NH, Fragomen AT, Rozbruch SR. Prevention of pin site infection in external fixation: a review of the literature. *Strategies Trauma Limb Reconstr*. 2016; 11(2): 75-85.
19. Peres LR, Marchitto RO, Pereira GS, Yoshino FS, de Castro Fernandes M, Matsumoto MH. Arthrotomy versus arthroscopy in the treatment of septic arthritis of the knee in adults: a randomized clinical trial. *Knee Surg Sports Traumatol Arthrosc*. 2016;