

A CADAVERIC STUDY ON ANATOMICAL VARIATIONS IN THE FEMORAL ARTERY AND ITS BRANCHES AT RNT MEDICAL COLLEGE

Anatomy

Mamta Meena

Senior Resident in Department of Anatomy, Karauli Medical College

Ramzan

Mohammed

Senior Resident in Anatomy Department, Sawai Madhopur Medical College

Neelgar

Yamuna Prasad

Senior Resident in Department of Surgery, Jhalawar Medical

Meena

Seema Prakash

Senior Professor and Head of Department, RUHS Medical College

ABSTRACT

Introduction: The femoral artery is a continuation of the external iliac artery. A good knowledge of vertical topography and significant patterns might aid in avoiding arterial damages during robotic and laparoscopic surgery. This is equally important for interventional radiologists during catheterizations, as well as for vascular surgeons, oncologists, and anatomists. **Methodology:** 46 formalin fixed limbs were dissected in Dissection Hall, Department of Anatomy, RNT Medical College, Udaipur, Rajasthan. **Results:** In our present study type 1 pattern was seen in 80.43%, type 2 pattern is seen in 15.21%, type 3 pattern is seen in 2.17% of cases. The range of DMP is in between (30 -50) mm. and the mean is 3.72. The superficial external pudendal artery was posterior to the arch of the great saphenous vein in 6.52% of cases. The deep external pudendal in 8.69% of cases, passes below the great saphenous vein. The origin of the femoral artery coincided with the mid-inguinal point in most of the cases (58.69%) **Conclusion:** The origin of the femoral artery to the mid-inguinal point have been observed. The femoral artery has a complex variation in its origin, relationship with the arch of the great saphenous vein, and branching patterns. Since branches of PFA involved in extensive anastomosis around the hip joint, which play an important role in providing alternative pathways, thereby helping surgeons to pick it for replacement surgeries for arteries like the coronary artery, the aorta, and the popliteal artery. The present study will be useful for surgeons as it provides guidance before surgical interventions, as much data is not available from southern Rajasthan on anatomical variations of the femoral artery and its branches.

KEYWORDS

INTRODUCTION

The femoral artery is a continuation of the external iliac artery. It begins behind the inguinal ligament, at the midinguinal point, i.e., midway between the anterior superior iliac spine and the pubic symphysis, and descends along the anteromedial part of the thigh in the femoral triangle. The femoral artery gives off several branches in the femoral triangle, including the superficial epigastric, superficial circumflex iliac, superficial external pudendal, deep external pudendal, and profunda femoris artery. It gives off muscular branches and the descending genicular artery within the adductor canal.

The profunda femoris artery is the largest and deep branch of the femoral artery that arises postero-laterally from the femoral artery about 3 - 3.5 cm distal to the inguinal ligament. It descends in the femoral triangle at first lateral to the femoral vessels lying on psoas, iliacus, and pectineus up to the upper border of the adductor longus, and it then passes behind the adductor longus that separates it from the femoral artery. It then descends on adductor brevis and magnus and goes back of the thigh as the 4th perforating artery through the 4th osseoponeurotic opening at the insertion of adductor magnus and anastomoses with the upper muscular branches of the popliteal artery. This terminal part is sometimes named the fourth perforating artery.

The profunda femoris artery gives off the lateral and medial circumflex arteries, perforating arteries and muscular branches. The descending genicular artery, the distal branch of the femoral artery, arises just proximal to the adductor opening and immediately supplies a saphenous branch.

AIMS AND OBJECTIVES

1. To study the variations in origin, course, and branching pattern of the femoral artery in cadavers.
2. To study the clinical importance of anatomical variations in the branching pattern of the femoral artery.

MATERIALS AND METHODS

1. Study Type- Observational study

2. Study Design- Descriptive cross-sectional study design

3. Study Setting- Dissection Hall, Department of Anatomy set up under R.N.T. Medical College, Udaipur, Rajasthan.

4. Sample Size- 46 formalin-fixed limbs (from 23 cadavers)

5. Study Subjects- Inclusion Criteria- Embalmed Cadavers without any external visible injuries and scar marks. **Exclusion Criteria-** 1. Cadavers where embalming is from the femoral artery. 2. Cadavers with any pathology of lower limbs.

OBSERVATIONS AND RESULTS



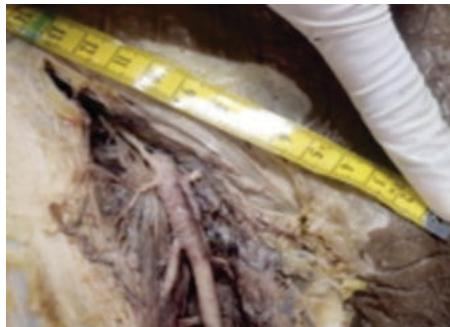

Photograph – 1 Measuring distance between anterior superior iliac spine and pubic symphysis showing that femoral artery arises from the midpoint distance. profunda femoris branch arising from medial aspect of femoral artery.



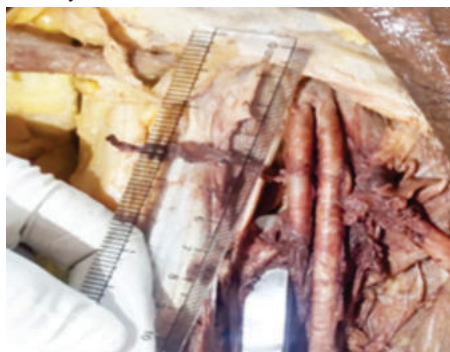

Photograph- 2 Higher origin of profunda femoris from femoral artery when measured from inguinal ligament

Table 1: Origin of profunda femoris from femoral artery

ASPECT OF ORIGIN OF PFA FROM FA	NO. OF CASES	PERCENTAGE
LATERAL	15	32.56%
POSTEROLATERAL	3	6.52%
POSTERIOR	26	56.52%
MEDIAL	1	2.173%
ABSENT	1	2.173%



Photograph- 3 profunda femoris artery is absent and all branches arising from femoral artery.



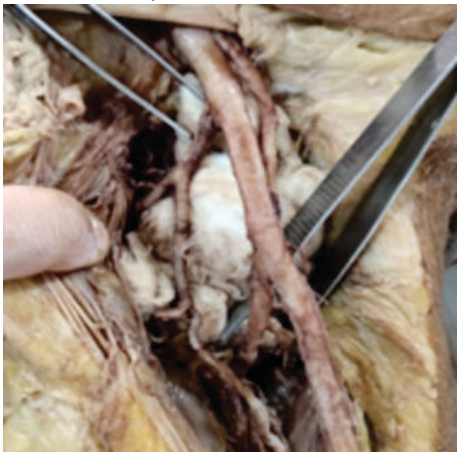

Photograph- 4 Profunda femoris artery arising just beneath inguinal ligament and lateral circumflex femoral artery arising from femoral artery



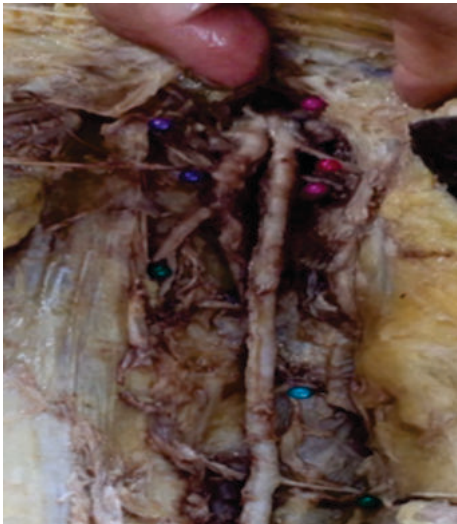

Photograph- 5 Additional branches arising near deep external pudendal artery

PARAMETER	NO. OF SPECIMENS	PERCENTAGE
BOTH LCFA AND MCFA FROM FA	1	2.17%
LCFA FROM PFA	38	82.60%
MCFA FROM P FA	42	91.30%
MCFA ABSENT	1	2.17%
LCFA FROM FA	3	6.52
MCFA FROM FA	2	4.34%
LCFA FROM BOTH FA & PFA	4	8.69%



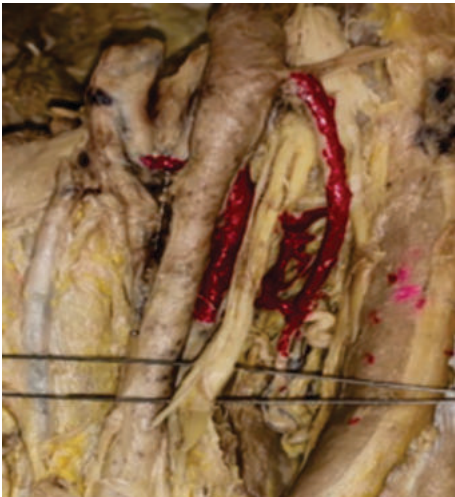

Photograph- 6 lateral circumflex arising from femoral and profunda femoris and making anastomosis in femoral triangle



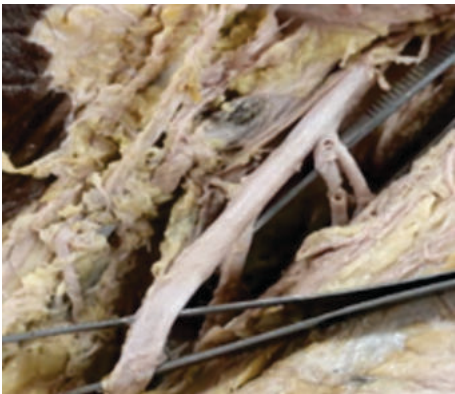

Photograph- 7 Lateral circumflex femoral artery arising from the femoral artery



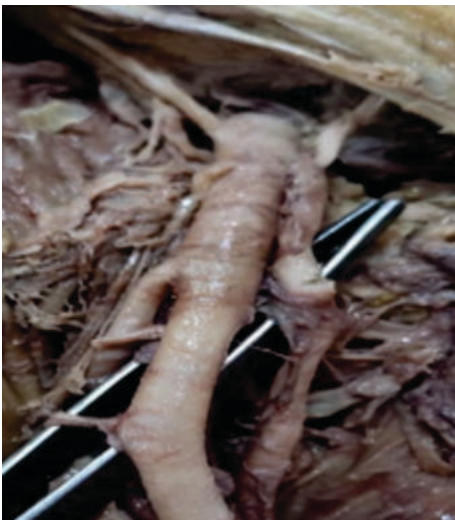

Photograph-8 Deep circumflex arising from femoral artery which is a branch of external iliac artery and deep external pudendal artery arising from profunda femoris.



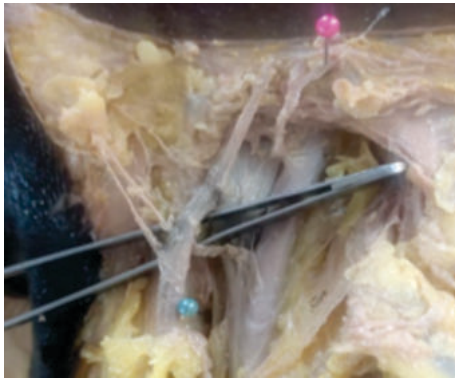

Photograph- 9 Superficial external pudendal artery passing below great saphenous vein.



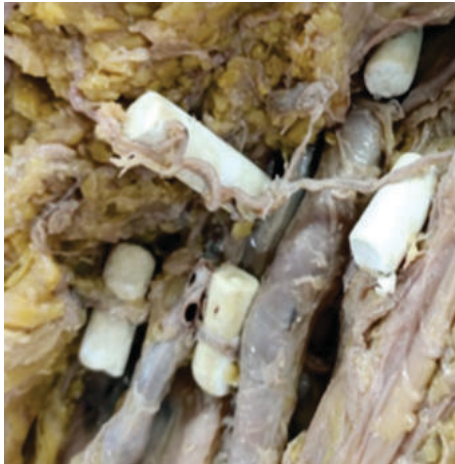

Photograph- 10 Superficial external circumflex femoral artery and superficial epigastric artery have common trunk and superficial external pudendal artery passes below great saphenous vein



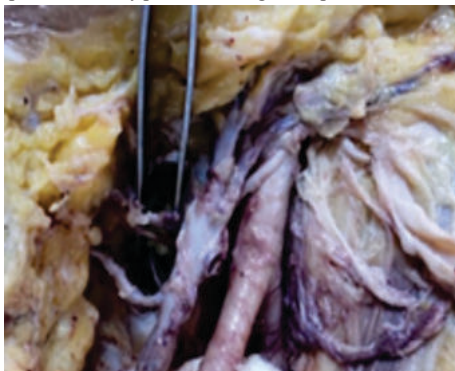

Photograph- 11 Deep external pudendal artery passes below great saphenous vein



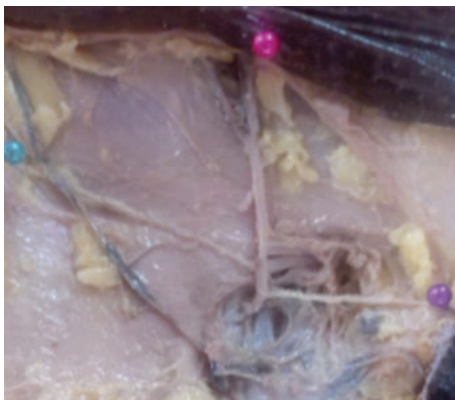

Photograph- 12 Common trunk of all three superficial branches of femoral artery.



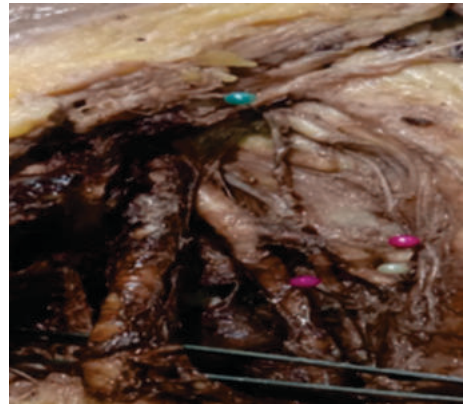

Photograph- 13 Superficial epigastric artery arising from profunda femoris artery instead of femoral artery



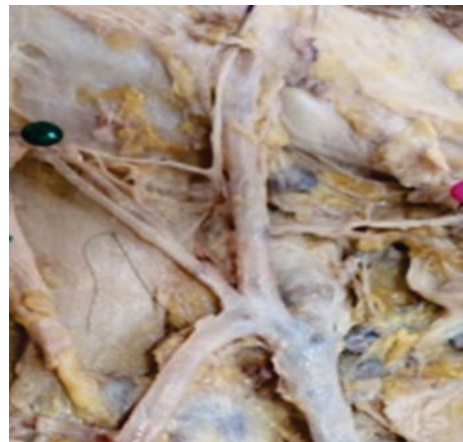

Photograph- 14 Superficial circumflex artery and superficial epigastric artery having common origin

DISCUSSION Classification Pattern²⁸:

Type 1 Pattern- (a) Lateral circumflex is branched distal to medial circumflex, & medial circumflex is arising from Profunda femoris.

(b) Medial circumflex is branched distal to Lateral circumflex & Profunda femoris, Medial circumflex are arising as a common trunk from the Femoral artery.

(c) Lateral circumflex is branched at the same level as the medial circumflex

Type 2 Pattern- (a) Profunda femoris, Lateral circumflex are arising as a common trunk from the femoral artery & Medial circumflex is arising as an individual branch from the Femoral artery

(b) Pattern- Medial circumflex arises from Profunda femoris & Lateral circumflex arises from femoral artery.

Type 3 Pattern- (a) Medial circumflex & Lateral circumflex both are arising from the Femoral artery.

Authors name	No. of limb (observed)	Type 1 (%of limbs)	Type2 (%of limbs)	Type3 (%of limbs)
Videu et al3, (1964)	70	60%	38.6%	1.5%
Marcade Etal,4 (1978)	100	66%	14%	20%
Guillot et al5, (1979)	90	63.3%	33.3%	1.1%
Massoud & fletcher etal6 (1997)	188	83.8%	9.2%	6.6%
Vasanti & rao et al28 (2019)	50	76%	20%	4%
Vishal k et al18 (2014)	48	56.2%	39.65%	4.2%
Present study	46	80.43%	15.21%	2.17%

S.No	Study	Distance of origin of pfa from mip in cms
1	Vuksanovic BA et al10 (2007)	3.5
2	Dixit et al7	4.75
3	Prakash et al14	4.2
4	Pretty rathnakar et al22 (2016)	4.33

5	Ashwini et al25	6.02
6	Present study	3.72

SUMMARY AND CONCLUSION

I hereby conclude that the femoral artery has a complex variation in its origin, relationship with the arch of the great saphenous vein, and branching patterns. I hope that this study of the branching pattern and surgical anatomy of the femoral artery will be useful to cardiologists, radiologists, plastic surgeons, and vascular surgeons in the future.

REFERENCES

- Susan S, Neel A, Rolfe B, Patricia C, Alan R, Michael G et al. "Gray's Anatomy the Anatomical Basis of Clinical Practice" pelvic girdle and lower limb.41st edition.2016;62(9)1337.
- Roger Warwick, Peter, Williams. "Gray s anatomy angiology"35 th edition 1973, (6)673.
- Videau J, Rideau Y, Bonjean P, Kamina P.A propos , du niveau d'origine de la femorale profonde en fonction de points de repères osseux du bassin.CR. Ass Anat1964; 49:1831-43
- Marcade E, Leguerrier A, Scarabin JM, Rioux C, Logeais Y, Lanchou G. L'arte, re fe morale profonde e'tude anatomoradiologique. Bull Assoc Anat 1978; 62:453-59
- Guillot M, Vanneville G, Escande G, Chazal J, Tanguy A.E'tude anatomique et syste'matisation des veines du pied. Bull Assoc Anat 1979;63:425-433
- Massoud.TF, Fletcher EW.Anatomical variants of the profunda femoris artery-an angiographic study. Surg Radiol Anat 1997;19(2):99-103.
- Dixit DP, Mehta LA, Kothari ML. Variations in the origin and course of profunda femoris artery. Journal of Anatomical Society of India. 2001;50(1):6-7.
- Fukuda H, Ashida M, Ishii R, Abe S, Ibukuro K. Anatomical variants of the lateral femoral circumflex artery: an angiographic study. Surg Radiol Anat. 2005;27(3):260-4.
- Dr. K. Rajeshwarie al-study of branching pattern and surgical anatomy of femoral artery.(2006-2009)Tamilnadu Dr.M.G.R medical university.
- Vuksanovic-Bozovic , Stefanivic N, Pavlovic S, Duraskovic R, Randelovic J. Analysis of deep femoral artery origin variances on fetal material. Facta Universitatis: Medicine and biology. 2007;14(3):112-116.
- Uzel M, Tanyeli E, Yildirim M. An anatomical study of the origins of the lateral circumflex femoral artery in the Turkish population. Folia Morphol (Warsz). 2008;67(4):226-30.
- Başkaya MK, Kiehn MW, Ahmed AS, Ateş O, Niemann DB. Alternative vascular graft for extracranial-intracranial bypass surgery: descending branch of the lateral circumflex femoral artery. Neurosurg Focus. 2008;24(2):E8
- Nasu H,Chiba S. "Rare case of femoral artery obturator artery".Anat Sci int. .2009;84(4):323-326.
- Prakash, Kumar J, Kumar BA, Jose BA, Kumar YS, Singh G. Variations in the origins of the profunda femoris, medial and lateral femoral Circumflex arteries: a cadaver study In the Indian population. Romanian Journal of Morphology and Embryology. 2010;51(1):167-170.
- Gaiotto FA, Vianna CB, Busnardo FF, Parga JR, Dallan LA, Cesar LA.. The descending branch of the lateral femoral circumflex artery is a good option in CABG with arterial grafts. Rev Bras Cir Cardiovasc. 2013;28(3):317.
- T.Manjappa, L.C.Prasanna. "Anatomical variations of profunda Femoris Artery and its branches-A Cadaveric study in south Indian population". Indian J surg2014(4):288-292.
- Brijesh R. Aghera, Priyanka Karunakar, Sujatha,K.T.Vijay, Sylvester. "Study of Lateral Circumflex Femoral Artery". Int J Anat Res2014, vol2(4):617-20.
- Vishal K, Murlimanju BV. Variability in the origin of Lateral and medial circumflex femoral arteries: an anatomical study in South Indians. International Journal of Anatomy and Research. 2014;2(4):692- 696. DOI: 10.16965/ijar.2014.528.
- Sangeeta J R, Minal K R, Jitendra K R, Bhedi,Amul N B. "Cadaveric study of Profunda femoris artery with some unique variations". Journal of clinical and diagnostic Research .2015; 9(5): AC01-AC03.
- Julius O, Musa M, Bethleen W, Beda O, Olabu, Emily M. "Variant Branching of the Common Femoral Artery in a Black Kenyan Population: Trifurcation is Common Anatomy". Journal of Africa, 2015; 4(1): 528-533.
- Walia S, Modi BS, Sharma S, Bindra GS. Cadaveric study of variations in branching pattern of femoral artery and profunda femoris artery. Int J Anat Res. 2016;4(4):3001-4.
- Santosh V W, Sadiqali A.S. "Anatomical variations of profunda femoris artery in Indian population "Annals of international medical and dental research 2022: vol8 (1),180-184ejbbs, 2016; 3(7) : 519-521
- Vanitha, Gajananand R. P., Chandrika G. Teli and H. S. Kadlimatti. "Variation In the branching pattern of femoral artery in a male cadaver: a case report." Ejbbs, 2016; 3(7), 519-521.
- Sween W, B S Modi, Shikha Sharma, G.S.Bindra. "Cadaveric study of variations in branching pattern of femoral artery and profunda femoris artery". Int J Anat Res. 2016;4(4):3001-3004.
- Ashwini c Appaji, Sanjay C. Desai. Morphometry of profunda femoris artery and its correlation with femoral artery: a cadaveric study. Int J Anat Res 2017;5(4.3):4770-4775. DOI: 10.16965/
- Dr Banani K, Dr Nabanita Cy, Dr Soham C, Dr Alpana De." A cadaveric study on the variation of branching pattern of femoral artery ". Indian Journal of Basic and Applied Medical Research, 2017;6 (3): 111-117.
- Ankur Tyagi, Rajni Patel, Shalik R Adhikari, Manu Gupta, Renu Mishra. "Variations in the branching pattern of femoral artery and Profunda Femoris artery in Western UP". International journal of scientific research.2018, Vol-7(6)93.98.
- A Vasanthi, Sunnapu umamaheswara rao. "Anatomical Study on Variations in Branching of Profunda Femoris Artery and its Circumflex arteries ". IOSR Journal of Dental and Medical Sciences (IOSR-JDMS)2019 vol18 (8),59-64.
- Amandeep kaur, Anshu Sharma, Mahesh Kumar Sharma. "Variation in branching pattern of femoral artery". Int J Anat Res 2019, Vol7(1.2):6171-77.
- Sujatha U, Prashanti K, Narasamma KT, Jayamma Ch. "Study of variations in the origin of profunda femoris artery in adult human cadavers". Int J Anat Res 2019, 7(1.2): 6187-91.
- Manicka Vasuki AK, Jamuna M, Mekala S, Elavarasi S and Hepzibah DJ. "Anatomical study of Profunda Femoris Artery and its Variations-Cadaveric Study". J Human Anat2019,3(2):000141.
- Sujatha U, Prashanti K, Narasamma KT, Jayamma Ch. Study of variations in the origin of profunda femoris artery in adult human cadavers. Int J Anat Res 2019, 7(1.2): 6187-91.
- Dr Gouri S J, Dr Lalan P S, Dr Manish K, Dr. S.K. Karn "Cadaveric study on branching pattern of femoral artery". International journal of scientific research, 2020;9 (10): 2277-8179.