



COINCIDENCE OF PRIMARY ALDOSTERONISM AND RENAL ARTERY STENOSIS – A RARE CAUSE OF HYPERTENSION

Wojciech
Zieleniewski

Unit of Endocrinology, SP ZOZ MSW, Lodz, Poland

Renata Michalak

Department of Cardiology, University of Medicine, Lodz, Poland

ABSTRACT

A case of primary aldosteronism (PA) coexisting with renal artery stenosis is reported. 77 year old woman was admitted to the unit of endocrinology due to resistant hypertension (despite a full recommended antihypertensive multidrug therapy) accompanied by severe headaches, weakness and dizziness. Laboratory findings showed abnormal levels of aldosterone, renin and serum potassium. Hormonal tests confirmed suspicion of PA. On CT scan the left adrenal gland adenoma was revealed. Six months after adrenalectomy (histopathological examination showed an aldosteronoma) high blood pressure with high level of aldosterone and low renin concentration was observed. Further investigation revealed stenosis of the right renal artery with enlarged right adrenal gland. The diagnosis of 'tertiary hyperaldosteronism' was suggested. Such coincidence as a cause of high blood pressure is found in less than 2 % of all published hypertension studies and may complicate both diagnosis and proper treatment.

KEYWORDS

hypertension, primary aldosteronism, renal stenosis

Introduction

Hypertension remains one of the most common diseases affecting more than 25% of the world population [1, 2]. Usually hypertension is of idiopathic origin, however, other diseases may cause high blood pressure, for example: renal diseases, cardiovascular malformations, drugs, hormonal disturbances - diabetes mellitus, acromegaly, pheochromocytoma, thyroid gland dysfunctions and primary aldosteronism. Coexistence of two or more forms of secondary hypertension in the same patient are very rare, but has been previously reported, and may suggest similar pathophysiological mechanism [3, 4].

In our report we would like to present a case of secondary hypertension caused by primary aldosteronism and renal artery stenosis. Such coincidence as a cause of high blood pressure is found in less than 2 % of all published cases of hypertension and may complicate both diagnosis and proper treatment [3, 4].

Case Report

A 77 year old woman with history of chronic coronary artery disease was admitted to the hospital for evaluation of resistant hypertension (despite a full recommended antihypertensive multidrug therapy) accompanied by severe headaches, weakness and dizziness. In her past history she underwent a primary coronary intervention of left anterior descending coronary artery (LAD) due to an acute coronary syndrome, intracerebral stroke, vascular by pass because of an abdominal aortic aneurysm and a correction of left renal artery stenosis. Besides of them, she had a pacemaker implantation and suffered from a paroxysmal atrial fibrillation and diabetes mellitus type 2.

On admission she was hypertensive with a blood pressure of 200/110 mmHg, equal in both arms. On examination there were no symptoms and signs of catecholamine disturbances, thyroid gland abnormalities and Cushing's syndrome. Renal bruit was not detected.

Routine investigation showed normal blood counts, normal blood urea nitrogen and creatinine with a low serum potassium of 3.45 mmol/l [normal range: 3.5 - 5.5]. Hormonal test-

ing revealed normal thyroid and glucocorticoid function with fT3 - 2.21 pg/ml [normal range 1.71-3.71]; fT4 - 0.98 ng/dl [normal range 0.70 - 1.4], TSH - 0.98 mIU/ml [0.27 - 4.2], ACTH level - 23,6 pg/ml [normal range 10 - 60], cortisol following 1 mg of dexamethasone - 0.91 mcg/ml. Vanillmandelic acid secretion was 4.5 mg/24 h [normal range 2 - 12]. Screening labs for primary aldosteronism were performed. Plasma aldosterone was high - 74.3 ng/dl (determination of plasma aldosterone - RIA assay, DPC, Los Angeles, USA) accompanied by low serum renin concentration (radioimmunoassay, DSL, Webster, USA) - 5.4 pg/dl. Saline infusion test showed decreased aldosterone concentration, but it remained above the level defined for positive testing [5] (the results are shown in Table 1). These results confirmed primary aldosteronism.

Table 1 about this

The patient underwent computed tomography (CT) of the abdomen which revealed enlarged left adrenal gland with a 19 x 16 mm adenoma (Figure 1). Moreover, the patient refused

Figure 1 about this

adrenal venous sampling. Because of her past medical history (prosthesis of aorta), a laparoscopic adrenalectomy was performed and the left adrenal mass was removed. The histopathological examination revealed a well defined adenoma consisted of mostly large and clear cells, some containing granular material, which responded to an aldosteronoma.

The recovery was uneventful on a low dose antihypertensive treatment but six months later a blood pressure was increased and symptomatic. She was readmitted for further examination. Laboratory findings included high plasma aldosterone - 64.6 ng/dl with low renin - 4.5 pg/ml and normal serum potassium. The results of saline infusion test were similar like before (Table 2).

Table 2 about this

She underwent another abdominal CT which showed stenotic right renal artery with enlarged right adrenal gland but without evident abnormal mass (adrenal hyperplasia?) (Figure 2).

Figure 2 about this

In respect of the patient age, previous surgery and accompanying diseases, the treatment of 25 mg/daily of eplerenone was started, with satisfactory blood pressure control and serum potassium.

The diagnosis of secondary hypertension and primary (tertiary?) hyperaldosteronism due to left adrenal adenoma and contralateral gland hyperplasia coexisting with bilateral renal stenosis was established.

Discussion

Coexistence of primary hyperaldosteronism and renal artery stenosis is an unusual cause of secondary and sometimes called "tertiary" hyperaldosteronism. There are only a few described cases of unilateral or bilateral adenomas of the adrenal gland accompanied by abnormalities in renal arteries. In older group of patients, stenosis of renal artery was usually due to atherosclerosis whilst in the younger group fibromuscular hyperplasia was found more frequently [6, 7, 8, 9]. Some authors connected this coincidence with very high levels of angiotensin-II observed in renovascular hypertension and prolonged adrenal stimulation in mechanism similar to tertiary hyperparathyroidism [10, 11].

In addition to the aldosterone-releasing influence of angiotensin-II, it was also shown to be a potent growth promoting peptide, especially in vascular smooth muscle cells and adrenal glomerulosa zone. Moreover, this proliferative potency of angiotensin-II was confirmed under experimental conditions in intact and regenerating rat adrenal cortex. Thus, elevated levels of angiotensin-II could contribute to the induction of an aldosteronoma [12].

In this brief report we present a case of a 77 year old woman with bilateral renal artery stenosis. The previously corrected left artery stenosis might have evoked left adrenal tumor with primary hyperaldosteronism probably due to prolonged high levels of angiotensin-II. The right renal artery stenosis dilatation was not performed in respect of patient's age and medical history, however, increased aldosterone concentration before left adrenalectomy could indicate the role of angiotensin-II as a tumor-promoting factor and needs further investigation [6, 13].

In conclusion, while treating patient with resistant hypertension one must remember about appropriate screening for secondary hypertension. Coexistence of renovascular abnormalities and primary hyperaldosteronism, first reported by Beevers et al. [14] complicates and prolongs the time to establish the cause of hypertension. However, proper diagnosis enables adequate management of the patient [4, 15].

Conflict of interests:

The authors have nothing to declare

Table 1

The results of standard saline infusion test at the first admission:

Time	Aldosterone [ng/dl]	Renin [pg/ml]
0'	74.3 ng/dl [Normal: 4-31]	5.4 pg/ml [Normal: 3.5-65.6]
240'	16.4 ng/dl [Normal: < 5.0]	5.4 pg/ml [not defined]

Table 2

The results of standard saline infusion test at readmission:

Time	Aldosterone [ng/dl]	Renin [pg/ml]
0'	64.6 ng/dl [Normal: 4-31]	4.5 pg/ml [Normal: 3.5-65.6]
240'	15.8 ng/dl [Normal: < 5.0]	4.7 pg/ml [not defined]

Figure Legend:

Figure 1:

An abdominal CT scan showing an adenoma in the left adrenal gland.



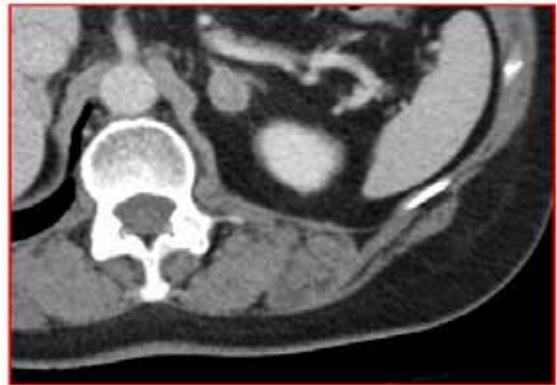

Figure 1



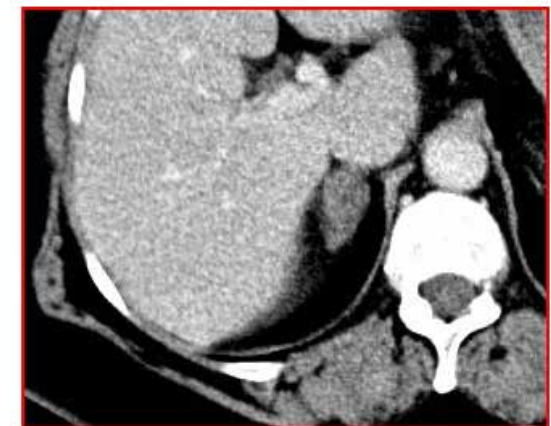

Figure 2

REFERENCES

1. Lewandowski J. Epidemiology of hypertension and examination of hypertensive patient. *Przew Lek* 2010; 13: 30-5. | 2. Zanchetti A. Challenges in hypertension: prevalence, definition, mechanisms and management. *J Hypertension* 2014; 32: 451-3. | 3. Borgel J, Springer S, Ghafoor J, Arndt D, Duchna HW, Barthel A, Werner S, Van Helden J, Hanefeld C, Neubauber H, Bulut D, Mugge A. Unrecognized secondary causes of hypertension in patients with hypertensive urgency/emergency: prevalence and co-prevalence. *Clin Res Cardiol* 2010; 99: 499-506. | 4. Myat A, Redwood SR, Quereshi AC, Spertus JA, Williams B. Resistant hypertension. *BMJ* 2012; 345: e7473. | 5. Nanba K, Tamanaha T, Nakao K, Kawashima ST, Usui T, Tagami T, Okuno H, Shimatsu A, Suzuki T, Naruse M. Confirmatory testing in primary aldosteronism. *J Clin Endocrinol Metab* 2012; 97: 1688-94. | 6. Chowdhury TA, Lasker SS. Coexisting renal artery stenosis and primary aldosteronism. *Nephrol Dial Transplant* 1997; 12: 2735-6. | 7. Mansoor GA. Coexistence of atherosclerotic renal artery stenosis with primary hyperaldosteronism. *J Hum Hypertens* 2000; 14: 151-3. | 8. Karagiannis A, Tziomalos K, Dona K, Pырpasopoulou A, Kartali N, Athyros V, Zamboulis C. Bilateral renal artery stenosis and primary aldosteronism in a diabetic patient. *QJMed* 2005; 98: 913-8. | 9. Nguyen QM, Kruger B, Kruger CD, Walberer A, Schenck B, Kisters K, Wenning M, Kramer BK. A 58-year-old hypertensive patient with primary hyperaldosteronism and renal artery stenosis. *Med Klin* 2010; 105: 276-80. | 10. Lim PO, Struthers AD, MacDonald TM. The neurohormonal natural history of essential hypertension: towards primary or tertiary hyperaldosteronism? *J Hypertens* 2002; 20: 11-5. | 11. Stokes GS, Monaghan JC, Roche J, Grunstein H, Gordon RD. Concurrence of primary aldosteronism and renal artery stenosis. *Clin Exp Pharmacol Physiol* 1992; 19: 300-3. | 12. Zieleniewski W. Modulation of the renin-angiotensin system may alter the adrenocortical regeneration. *Cytobios* 2001; 104: 127-32. | 13. Takenaka T, Nishikawa A, Nakahara K, Hattori S, Yokoyama T, Izawa A. A case of primary aldosteronism with renovascular hypertension. *Jpn J Med* 1990; 29: 429-32. | 14. Beevers DG, Brown JJ, Ferriss JB, Fraser R, Lever AF, Robertson JL, Tree M. Renal abnormalities and vascular complications in primary hyperaldosteronism. Evidence on tertiary hyperaldosteronism. *QJMed* 1976; 45: 401-10. | 15. Stowasser M. Hyperaldosteronism: primary versus tertiary. *J Hypertens* 2002; 20: 17-9.