Original Research Paper

RADIOLOGY

STUDYASSESSING THE SEVERITY OF DIABETES ON RENAL MORPHOLOGY USING ULTRASOUND.

Dr.Priti Kapoor.	Associate Professor, Department of Radiology, MGM Medical College and Hospital, Sector 1, Kamothe, Navi Mumbai. 410209
Dr.PankajChaudhari	Resident, 304/5, SadhanaDarshanChs, Kopar road, Near kopar station, Dombivli (west) 421202.

ABSTRACT

INTRODUCTION: Ultrasound reveals that the diabetes has direct impact on kidney morphology.
AIM AND OBJECTIVES: To study with aid of ultrasonography, the impact of Diabetes on Renal morphology.
METHODS: This is a prospective analysis of diabetic patients using ultrasonography who were been treated at our institution from December 2016 to January 2017.
RESULTS: In early Diabetes cortex enlargement and atrophied medulla and the renal enlargement wasnoted. In late Diabetes the kidney is more echogenic with loss of corticomedullarydifferentiation, the patient requiring dialysis or kidney transplantation.
DISCUSSION: The early and timely diagnosis of the impact of diabetes on Renal morphology by ultrasonography has substantial impact over instituting appropriate treatment and timely surgical intervention.
CONCLUSION: The ultrasound scanning has been the best choice for abdominal diagnosis of diabetes impact on kidneys and disease assessment.

KEYWORDS	Ultrasound, Kidneys, Morphology, Diabetes, Impacts.

INTRODUCTION
Diabetes mellitus is a syndrome of impaired carbohydrates, fat and protein metabolism caused by either lackof insulin secretion or decreased sensitivity of the tissue to insulin. There are two general types of diabetes mellitus.

Type 1 diabetes, also called Non-Insulin Dependent Diabetes Mellitus (NIDDM), is caused by lack of insulinsecretion. Type 2 Diabetes, also called Insulin Dependent Diabetes Mellitus (IDDM), is caused by decreasedsensitivity of target tissue to metabolic effect of insulin. This reduced sensitivity to insulin is called insulinresistance. In both types of diabetes mellitus, metabolism of all foodstuffs is altered. Basic effect of insulinlack or insulin resistance on glucose metabolism is to prevent the efficient uptake and utilization of glucose bymost cells of the body, except those of the brain. As a result, blood glucose concentration increases, cell utilizationof glucose falls increasingly lower, and utilization of fats and proteins increases. [1]

Also the chronichyperglycaemia of diabetes is associated with long-term damage, dysfunction and failure of different organs, especiallythe eyes, kidneys, nerves, heart and blood vessels. [2]

The detection of diabetes could be carried out by different methods, such as creatinine level in blood andsugar level, in addition to ultrasound as non-invasive tool. In the assessment of diabetes impact on kidney'smorphology using ultrasound, Saddiget al. [3] showed that there was abnormal renal echogenicity with nephropathyGrade 1 which was so greater than Grade 2 that showed decreased renal size among diabetic patients.

Also, the utilization of ultrasound to evaluate the presence of nephropathy, due to diabetes, has been highlightedby Hricaket al. [4] and Fiorini and Barozzi[5] in which they evaluate it by comparing the echogenicity of the renal cortex, medulla and pelvic sinus with that of the adjacent liver and spleen (assuming that the liver and spleen present normal echogenicity). Echogenicity is divided into four different grades from 0 to 3: a) parenchyma appears hypoechoic when compared with the liver parenchyma; b) parenchyma appears isoechoic when compared with the liver parenchyma; c) parenchyma appears hyperechoic when compared with the liverparenchyma.

A renal ultrasound is typically obtained to measure the renal size and echogenicity. Renal enlargement may beseen early in diabetes due to hyper filtration, while in late stages the kidneys diminish in size from glomerulosclerosis.In addition, renal cortical hyper echogenicity is seen suggesting deteriorated renal function. Ultrasoundis also used to exclude non diabetes-related renal disorders, e.g. renal stones, masses or hydronephrosis[3] [6].

Renal length and volume measurements are clinically relevant, serving as surrogates for renal functional reserve, and are used frequently as the basis for making clinical decisions. Serial measurements can also provideinformation regarding disease progression or stability. A number of reports have described ultrasonographymeasurement of renal length and volume in the healthy Western population [7] [8], but there are scant dataregarding MR measurement of renal dimensions in adults.

The kidney size of a patient is a valuable diagnostic parameter in urological and nephrologic practice, whilethe leading anatomy text describes the adult kidney as 12 cm long, 6 cm wide and 3 cm deep [9]. Further reviewof the literature shows that the renal size varies with age, gender, body mass index, pregnancy and concomitantconditions. Renal size may be an indicator for the state kidney and therefore, kidney function or physiology[10] [11], and it is valuable in monitoring unilateral kidney disease through comparison with the other, uninvolvedone i.e., the healthy kidney [12]. Also, an increased BMI (25 kg/m2) has been associated with increasedprevalence of diabetes mellitus, hypertension and dyslipidaemia [10]. The impact of diabetes in renal system canalso appear as a change in cortical echogenicity and thickness in case of diabetic nephropathy relative to normalones that have been mentioned by Benjamin et al. [13] in which they found that the kidney lengths were 12.4 ±0.9 cm for men and 11.6 ± 1.1 cm for women, and that kidney volumes were 202 ± 36 ml for men and 154 ± 33ml for women.

AIM AND OBJECTIVES
- To study with aid of ultrasonography, the impact of Diabetes on Renal morphology.
- To establish that ultrasonography has significant role in assessing the diabetes severity.

MATERIALS AND METHODS
- Over a period of 3 months, 50 diabetic patients referred for

ultrasonography of abdomen to M.G.M hospital were evaluated.

- This is an analysis of diabetic patients using ultrasonography who were been treated at our institution from December 2016 to January 2017.

- The collected data was patient age, height, weight, kidneys size, ultrasound findings of involved kidneys, duration of diabetes and residence region.

Preparation of Patients:
No preparation was required since only plain study was indicated in patients.

Plan of study:
Details were recorded on data sheet immediately before or after the sonography of the patient.

Equipment:
- The examinations were done using PHILIPS HD 15 ultrasound machine.

- Gray-scale B-mode imaging with curvilinear transducer 3 MHz for the patients who have been referred for renal system scanning was used.

- Their average age was 46.9 ± 8.8 years old.

Ultrasound Technique:
- The scanning was performed from posterior-lateral direction for obese patient.

- Anterior-lateral direction for thin patients.

- The kidneys sizes were calculated from the multiplication of width and length.

INCLUSION CRITERIA
- Adults aged >= 18 yrs.
- Patients with diagnosed Diabetes Type II.

EXCLUSION CRITERIA
- Paediatric cases
- Type 1 diabetes patients.

OBSERVATIONS AND RESULTS
Average age was 46.9 ± 8.8 years old.

Correlation between age in yeas and BMI in (Kg/m^2) was calculated, it revealed that the BMI decreased in a linear form following the ageing among diabetic patients.

Correlation between BMI in (Kg/m^2) and kidney size in cm was studied, it showed that the Kidneys size increases following the BMI increment among diabetic patients in a linear form.

Correlation between duration of diabetes in years and kidney size in cm was also studied. It revealed that the kidneys size had decreased following the duration of the disease (diabetes) in a linear form.

Sonographic appearance of diabetes impact in renal morphology, which was studied showed the mean kidney length was 14.5 cm, an enlarged renal cortex in the range of 2 - 2.3 cm and atrophied medulla.

In late cases in which the kidney was more echogenic with loss of corticomedullary differentiation, the patient requiring dialysis or kidney transplantation.

Such results are relative to common normal cases that showed a renal cortex thickness of 1.0 - 1.6 cm and a kidney length of 9.2 - 10.8 cm.
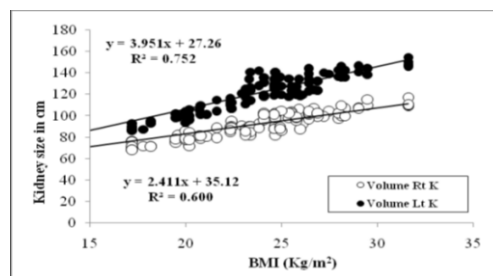

CHART 1: CHART SHOWINGCORELATION BETWEEN BMI in (Kg/m^2) ANDKIDNEY SIZE IN CM.

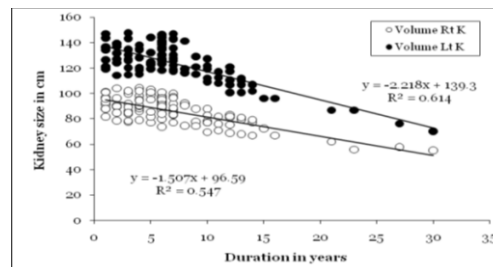

CHART 2: CHART SHOWINGCORELATION BETWEENDURATION IN YEARSANDKIDNEY SIZE IN CM.
ILLUSTRATIVE CASES

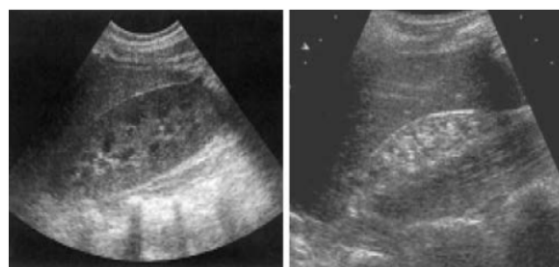

FIG. 1:The abnormal renal parenchymal echogenicity: (a) Grade 1 nephropathy high echogenicity; (b) Grade 3 nephropathy (also notice the small renal size in (a) due to chronic nephropathy)
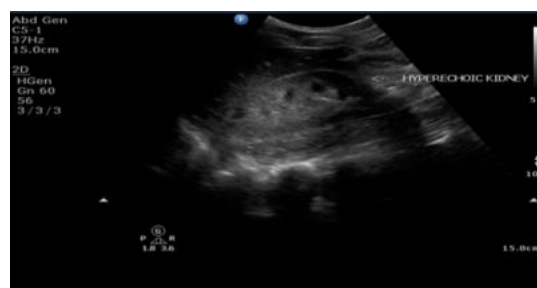

FIG.2: Hyperechoic kidney.

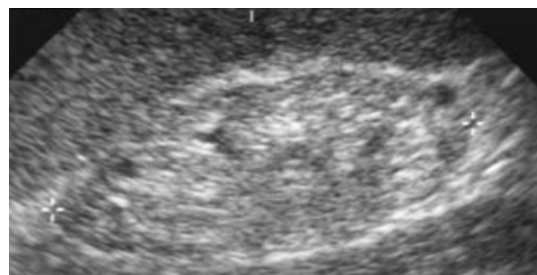

FIG. 3:Late case in which the kidney is more echogenic with loss of corticomedullary differentiation.

DISCUSSION

BMI decreases in a linear form following the aging among diabetic patients.

Such correlation is significant as, the decreasing phenomena could be ascribed to the decreasing of function which in turn influenced by a reduction in nitric oxide production (a potent vasodilator) in tissues.

In addition, there is a reduction in beta adrenergic receptor sensitivity associated with the aging process which in turn reducing the ability of the sympathetic nervous system to respond to stress.

Kidneys size has been decreases following the duration of the disease (diabetes) in a linear form. However, the renal hypertrophy has been observed during the early stage only and gradual reduction in size following the long duration.

In this realm, Inomata stated that in humans' diabetic renal hypertrophy can persist for several years despite good glucose control, which could be ascribed to the compensation of the kidney to clear threefold incidence of micro-albumin urea and almost threefold faster decline in GFR during the years.

Other investigators have related an increase in kidney size with an increased glomerular filtration rate in early stage diabetes mellitus while size shrinking occur in late stages which is consider as a main mark for renal failure.

CONCLUSION

The ultrasound scanning has been the best choice for abdominal diagnosis and diseases assessment. It reveals that the diabetes has direct impact on kidney morphology in view of renal volume enlargement and cortical thickening in early stage, then atrophied and echogenic in late stage. Such finding could be utilized successfully to assess the diabetes severity and stage as well as to determine the treatment model.

REFERENCES

1. Guyton, A.C. and Hall, J.E. (2006) Text Book of Medical Physiology. 11th Edition, Elsevier Saunders, Philadelphia,972.
2. Dabla, P.K. (2010) Renal Function in Diabetic Nephropathy. World Journal of Diabetes, 1, 48-56. http://dx.doi.org/10.4239/wjd.v1.i2.48
3. Jastaniah, S.D., Alsayed, N.M., Awad, I.A., Fida, H.R. and Elniel, H.H. (2013) Evauation of Renal Disorders in Type 2 Diabetic Patients Using Ultrsonography. Open Journal of Medical Imaging, 3, 165-170. http://dx.doi.org/10.4236/ojmi.2013.34024
4. Hricak, H., Cruz, C., Romanski, R., Uniewski, M.H., Levin, N.W. and Madrazo, B.L. (1982) Renal Parenchymal Disease: Sonographice Histologic Correlation. Radiology, 144, 141-147. http://dx.doi.org/10.1148/radiology.144.1.7089245
5. Fiorini, F. and Barozzi, L. (2007) The Role of Ultrasonography in the Study of Medical Nephropathy. Journal of Ultrasound, 10, 161-167. http://dx.doi.org/10.1016/j.jus.2007.09.001
6. Van Den Noortgate, N., Velghe, A., Petrovic, M., Vandewiele, C., Lameire, N., Voet, D. and Afschrift, M. (2003) The Role of Ultrasonography in the Assessment of Renal Function in the Elderly. Journal of Nephrology, 16, 658-662.
7. Allan, P., Meire, H., Cosgrove, D., Dewbury, K. and Farrant, P. (2001) The Normal Kidney. In: Clinical Ultrasound: A Comprehensive Text, 2nd Edition, Churchill Livingstone, New York, 513-528.
8. Bakker, J., Olree, M., Kaatee, R., de Lange, E.E., Moons, K.G., Beutler, J.J. and Beek, F.J.A. (1999) Renal Volume Measurements: Accuracy and Repeatability of US Compared with That of MR Imaging. Radiology, 211, 623-628. http://dx.doi.org/10.1148/radiology.211.3.r99jn19623
9. Standring, S., Borley, N.R., Collins, P., Crossman, A.R. and Gatzoulis, M.A. (2008) The Anatomical Basis of Clinical Practice (Gray's Anatomy). 4th Edition, Churchill Livingstone, Edinburgh.
10. Shcherbak, A.L. (1989) Angriographic Criteria in the Determination of Indications for Organ Preserving Surgery in Renal Artery Occlusion. KlinicheskaiaKhirurgiia, 2, 5.
11. Guzman, R.P., Zierler, R.E., Isaacson, J.A., Bergelin, R.O. and Strandness Jr., D.E. (1994) Renal Atrophy and Arterial Stenosis. A Prospective Study with Duplex Ultrasound. Hypertension, 23, 346-347. http://dx.doi.org/10.1161/01.HYP.23.3.346
12. Yamaguchi, S., Fujii, H. and Kaneko, S. (1990) Ultrasonographic Study in Patients with Chronic Renal Failure. Part 1. Ultrasonic Measurement of Renal Size and Analysis of Renal Ultrasonotomograms. Nippon Hinyokika Gakkai Zasshi,81, 1175-1177.
13. Cheong, B., Muthupillai, R., Rubin, M.F. and Flamm, S.D. (2007) Normal Values for Renal Length and Volume as Measured by Magnetic Resonance Imaging. Clinical Journal of the American Society of Nephrology, 2, 38-45. http://dx.doi.org/10.2215/CJN.00930306